

## CHAPTER 77

# Idiopathic Pulmonary Fibrosis

Brendan M. Corcoran

### *Definition and Etiology*

Pulmonary fibrosis is a pathological end-result of lung parenchymal inflammation. In humans, pulmonary fibrosis is a potential consequence of a wide range of clinical conditions including primary lung disorders (e.g., bronchopneumonia, eosinophilic pneumonia, or acute respiratory distress syndrome); connective tissue diseases (e.g., rheumatoid arthritis); inorganic and organic environmental or occupational pollutants (e.g., silicosis or farmer's lung); drug toxicity (e.g., bleomycin or amiodarone); and idiopathic fibrotic disorders (e.g., idiopathic pulmonary fibrosis or autoimmune pulmonary fibrosis).<sup>1</sup> The extent to which conditions such as the connective tissue disorders and autoimmune diseases result in lung fibrosis in the dog and cat is unknown.

There are specific conditions in both humans and animals in which lung fibrosis is an inevitable pathological consequence of the disease. In humans, this group of diseases is dominated by the occupational/environmental lung diseases and the poorly classified conditions that are grouped under the term idiopathic pulmonary fibrosis (cryptogenic fibrosing alveolitis).<sup>2,3</sup> Information on IPF in the dog and cat is sparse. Recently, lung fibrosis conditions (e.g., chronic pulmonary disease in West Highland white terriers) that are believed to be analogous to idiopathic pulmonary fibrosis in humans have been recognized and partially reported in both the dog<sup>4,5</sup> and cat.<sup>6</sup> In addition, lung fibrosis has been recognized for many years in association with paraquat poisoning in dogs<sup>7,8</sup> and as a complication of Cushing's syndrome<sup>9</sup>; more recently, it was recognized in a case of naturally-occurring bronchiolitis obliterans with organizing pneumonia (BOOP) in a dog.<sup>10</sup> Previously, anecdotal references to a chronic fibrosing condition have appeared periodically in the veterinary literature,<sup>11,12</sup> and two older papers probably described the same clinical entity as IPF.<sup>13,14</sup>

Idiopathic pulmonary fibrosis (IPF) (known as cryptogenic fibrosing alveolitis [CFA] in the United Kingdom and Europe) is a diagnosis of pathological exclusion, where there is no alternative explanation for the cause of lung fibrosis and the lung pathology has clearly identifiable pathological changes. In humans, IPF is a disease of middle to old age, but there is a familial form, believed to in-

volve an autosomal recessive trait with variable penetrance, seen predominantly in the 20- to 40-year age group.

Although there is extensive understanding of the etiology of the diseases that secondarily cause lung fibrosis, little is known of the possible causes of IPF. However, the potential involvement of environmental pollutants cannot be discounted.<sup>15</sup> In humans, the disorder appears to occur in susceptible individuals, and there is evidence that viral, immunologic, and genetic factors play a role in the etiopathogenesis of the disease.<sup>3</sup> IPF in the dog appears to be breed-prevalent, occurs most commonly in the West Highland white terrier (which is prone to allergic skin disease), and Giant cells (epithelial syncytia) reminiscent of viral infection have been noted in lung histopathological sections from affected dogs.<sup>4,13</sup> Anecdotal reports of human patients dating the onset of their symptoms from a flu-like illness have increased speculation that a viral etiology might be implicated.<sup>3</sup> There is an increasing body of evidence associating Epstein-Barr virus (EBV) infection and, to a lesser extent, adenovirus infection with IPF in some human patients.<sup>16-18</sup> Whereas EBV replication is known to occur in the type II alveolar epithelial cells, the exact role of EBV in the pathogenesis of IPF is unknown. It has been suggested EBV acts as an immune trigger or contributes directly to lung injury.<sup>16</sup> Following infection the virus becomes latent, but can continue to promote chronic inflammation and repair, leading to fibrosis.<sup>17</sup> It is recognized that latent viruses can maintain the inflammation and tissue damage caused by other types of injury such as environmental pollutants,<sup>17</sup> and it is possible that a complex interaction between genes, viruses, and environment might be the trigger for IPF. Intriguing preliminary findings from the North West Lung Centre, Wythenshawe Hospital, Manchester, UK, have tentatively identified a clinical improvement in IPF patients treated with antigammaherpes drugs, but the completed data from these studies are not yet available.

### *Pathophysiology and Pathogenesis*

The underlying pathological mechanisms of fibrosis, either in the lung or in any other organ system, are complex

and incompletely understood.<sup>18</sup> End-stage lung fibrosis represents an aberrant remodelling process in response to injury.<sup>3,19</sup> The reason for scar formation rather than return to normal structure and function is unknown, but the key to the fibrotic response appears to be the up-regulation of gene expression for a range of cytokines. In particular there is mounting evidence that the transforming growth factor  $\beta$  family (TGF- $\beta$ ) is one of the most important groups of cytokines affecting the function and response of fibroblasts and Type II pneumocytes in the lung fibrosis response.<sup>20</sup> The identification of specific intracellular signals and associated gene expression offers new potential drug therapies for the fibrotic lung diseases.

Further upstream in the pathogenesis of lung fibrosis, a number of other mechanisms have the potential for drug targeting. Both acute and chronic inflammatory mechanisms are implicated in the induction and maintenance of fibrosis. A wide range of inflammatory mediators (e.g., eicosanoids, destructive tissue enzymes, and cytokines such as interleukin-1 [IL-1] and tumor necrosis factor- $\alpha$  [TNF- $\alpha$ ]) prime resident tissue cells to increase production of both matrix proteins and additional cytokines such as IL-6, IL-8, and TGF- $\beta$ .<sup>19-21</sup> Tissue fibroblasts are stimulated to differentiate and proliferate, and to increase production of collagen and other extracellular matrix proteins. The overall process is dynamic with multiple interactions between inflammatory cells and the fibroblast/fibrocyte system; thus the end result of the response to injury cannot be predicted. In lung fibrosis the capacity to arrest aberrant scar formation appears to be overwhelmed, resulting in loss of functional lung, altered lung physiology, and severe clinical signs.

### *Incidence, Prevalence, and Epidemiology*

The incidence of IPF in the dog and cat is unknown, but the condition appears to be prevalent in the terrier breeds and in the West Highland white terrier in particular.<sup>4,5,13</sup> Reports of the incidence of IPF in humans vary greatly and in part reflect the difficulty in diagnosis. The prevalence in the United Kingdom is approximately 6 per 100,000, but closer to 30 per 100,000 in the United States.<sup>22</sup> The overall incidence of human IPF is rising, which probably reflects improvement in diagnosis, and a similar trend may be expected in veterinary medicine as we become more aware of the disease. A gender bias towards males has also been reported for IPF in humans, with males twice as likely to be affected.<sup>22</sup> In one study of West Highland white terriers, 17 were male and 12 were female, giving an approximate ratio of 60% to 40%.<sup>4</sup> The identification of a true male gender bias for IPF in the dog will rely on identification of a much larger number of cases. IPF has a median age of onset of approximately 9 years in the West Highland white terrier.<sup>4</sup>

The incidence of paraquat poisoning is low and sporadic and has become less common over the years because of its reduced use as a herbicide and because of safer handling and storage. Paraquat intoxication does not appear to have an age prevalence, although in one

report the majority of dogs were under 5 years of age.<sup>7</sup> Recently a single case of lung fibrosis, similar to interstitial pneumonia in humans, has been reported in a cat, but the condition appears to be rare in this species.<sup>6</sup>

### *Risk Factors and Environmental Influences*

The question of whether or not environmental industrial airborne pollutants are implicated in canine lung fibrosis is problematic. Obviously, occupational hazard is very important in the genesis of human lung fibrosis.<sup>2</sup> It has been speculated that a single case of BOOP in a dog with attendant lung fibrosis could have been caused by exposure to airborne toxins in the owner's workshop.<sup>10</sup> The author has seen one case of suspected lung fibrosis in a springer spaniel that had ready access to a pottery workshop where the workers used protective face masks, and speculated that the lung disease might have been caused by inhaled particulate material present in the workshop environment. However, beyond such occasional anecdotal reports there is no direct evidence that environmental pollutants are implicated in canine lung fibrosis.

### *Historical Findings, Clinical Signs, and Progression*

Apart from breed predisposition, the only other specific historical features of IPF in the dog are the slow onset and progression of the disease. In the author's experience, coughing occurs late in the disease process and may be the prime reason the owner seeks veterinary advice. The owner may have noted exercise intolerance, dyspnea, and tachypnea, but attributed these signs to advancing age rather than primary respiratory disease.<sup>4</sup> Approximately 30% of cases are presented because of dyspnea. Additional clinical features include intermittent cyanosis and presyncope or syncope. Because the majority of affected dogs are over 9 years of age, concurrent medical problems (e.g., musculoskeletal disorders, endocrinopathies such as hypothyroidism<sup>5</sup> and hyperadrenocorticism, and obesity) may complicate the clinical picture. Additional respiratory conditions can also be present, particularly tracheal collapse and chronic bronchitis, further complicating the clinical presentation. Apart from these presenting signs the dogs are often bright, alert and responsive, and have normal appetite. Despite the respiratory impairment the owners are usually content with the dogs' overall quality of life.

Humans with IPF have a similar clinical presentation, with coughing and breathlessness occurring in equal numbers of patients, and bilateral basilar crackles audible on auscultation in most cases. Finger clubbing is seen in approximately half of the patients.<sup>22</sup> In one report, 30% of human patients had evidence of a concurrent immunological disorder (e.g., polyarthritis, chronic active hepatitis, and Sjögren's syndrome) with the remainder having "lone" CFA.<sup>23</sup> Although there is a single

case report of a dog with lung fibrosis and polyarthritis that might have been an early report of IPF,<sup>14</sup> the incidence of concurrent immunological disorders with IPF in the dog is unknown. In the author's experience, concurrent immunological disease appears to be unusual.

The main finding on physical examination in dogs is diffuse pulmonary crackles on thoracic auscultation. Wheezes and rhonchi can also be auscultated in many cases. The intensity of the crackles can be sufficient to make auscultation of the heart difficult.<sup>4,5</sup> Varying degrees of dyspnea, tachypnea, and cyanosis can also be noted.

Specific information on disease progression of canine IPF is not readily available, but it appears to be a slowly progressive disease, and deterioration is inevitable irrespective of treatment. Eventually respiratory failure develops and euthanasia is performed. The expected survival time from the onset of clinical signs varies widely. A range of 3 to 41 months has been reported in the West Highland white terrier, with a median survival of 15.5 months.<sup>4</sup> In human IPF, the median survival can be up to 12 years for desquamative interstitial pneumonitis (DIP), but is only 5 years for the more common usual interstitial pneumonitis (UIP) form. End-stage pulmonary fibrosis in humans results in extreme respiratory distress and total incapacity, followed by death caused by intractable hypoxemia and respiratory failure.<sup>2</sup>

## Differential Diagnosis

The major differential consideration in dogs with IPF is chronic bronchitis.<sup>4</sup> Chronic bronchitis is also a disease of small terrier breeds, has a similar clinical presentation and course to IPF, and diffuse pulmonary crackles can be heard on chest auscultation.<sup>24-26</sup> In contrast to IPF, dogs with chronic bronchitis often have minimal radiographic changes and have bronchoscopic evidence of the disease.<sup>25,27</sup> Diffuse pulmonary crackles are also a cardinal sign of pulmonary edema, and conditions causing congestive heart failure and noncardiogenic pulmonary edema must be considered. As IPF results in nonspecific diffuse interstitial radiographic changes, a wide range of interstitial lung diseases (e.g., respiratory infections, pulmonary infiltration with eosinophils, and infiltrative neoplasms) should be considered differential diagnoses for IPF.<sup>4</sup>

In humans, the main differential considerations are the occupational/environmental lung disorders and the connective tissue disorders. An exhaustive list of unclassified (primary) disorders resulting in interstitial disease must also be considered, including sarcoidosis, eosinophilic pneumonia, and acute respiratory distress syndrome.<sup>1</sup>

## Diagnostic Tests

Thoracic radiography is important in the diagnosis of IPF in the dog because collection of diagnostic biopsy material is unlikely. The radiographic changes can vary but tend to reflect the severity of the clinical presentation with varying degrees of a diffuse interstitial pattern and right-sided cardiomegaly (Figures 77-1, A and B)<sup>4,5,13</sup> The sensi-



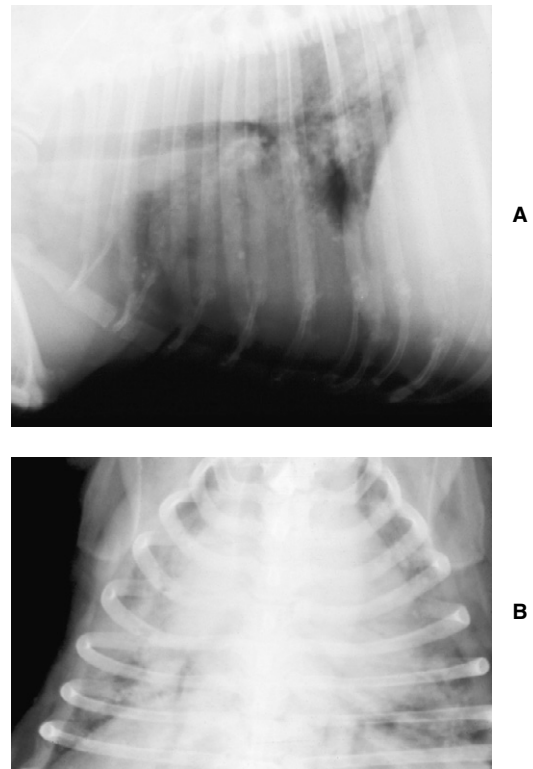

**Figure 77-1.** **A**, Lateral and **B**, ventro-dorsal radiographs of the thorax of a dog with histopathologically confirmed idiopathic pulmonary fibrosis, showing a marked diffusely increased interstitial pattern.

tivity and specificity of radiography in the diagnosis of IPF in the dog is unknown. In human IPF the sensitivity and specificity of radiography is very poor, and there is a very poor correlation with severity of disease, unless honeycombing (advanced disease) is present.<sup>3</sup> The radiographic changes in humans can have a more patchy distribution compared with the dog, with an interstitial pattern usually described as reticular or reticulonodular.

Open lung biopsy is the main method for definitive diagnosis of lung fibrosis and the other interstitial lung diseases in humans,<sup>28</sup> but has not been widely adopted in veterinary patients. Although biopsy is necessary for confirmation of lung fibrosis, in a British Thoracic Society study, diagnosis of CFA in humans was still made on the basis of clinical findings in 60% of cases.<sup>29</sup> These clinical findings included breathlessness, finger clubbing and bilateral basilar crackles, typical chest radiographic features, and evidence of impaired gas transfer on lung function tests. Similarly, in dogs with IPF a strong tentative diagnosis can be made on the basis of the clinical presentation of chronic-onset coughing and dyspnea, diffuse pulmonary crackles, and radiographic changes, without necessarily undertaking invasive diagnostic procedures.<sup>4,5</sup> The utility of blood gas analysis in the diagnosis of IPF in dogs is not known, but severely affected individuals have hypoxia with normo- or hypocapnia and alveolar-arterial oxygen gradients typical of ventilation-perfusion mismatch.<sup>4</sup> In human IPF,



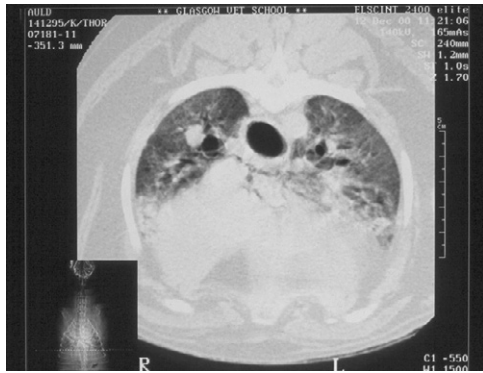

**Figure 77-2.** High-resolution computed tomography image of a dog with suspected idiopathic pulmonary fibrosis at a level slightly caudal to the tracheal bifurcation. Notice the generalized ground-glass lung opacity and additional areas of consolidation in the lung periphery. (Courtesy Dr. T. Schwarz, University of Glasgow.)



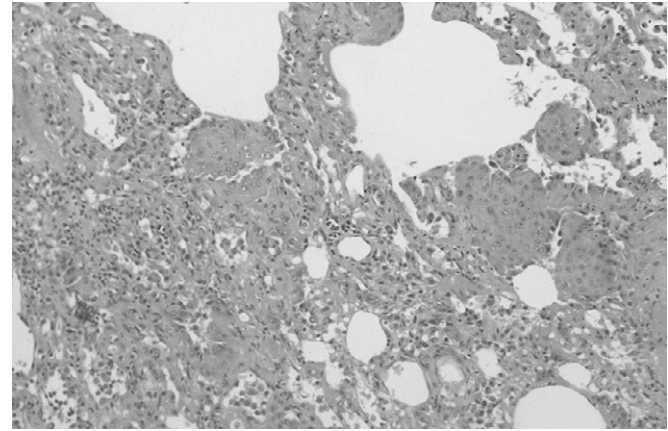

**Figure 77-3.** H & E stained section of lung from a dog with idiopathic pulmonary fibrosis. The section illustrates the marked destruction of normal lung architecture, with squamous metaplasia, alveolar fibrosis, and diffuse inflammation.

pulmonary function tests (e.g., measurement of total lung capacity, single breath carbon monoxide diffusing capacity, and oxygen desaturation on exercise) are also used for the initial diagnosis and assessment, and for monitoring progression and response to therapy.<sup>1,30,31</sup>

In humans, imaging modalities such as high resolution computed tomography (HRCT) can improve diagnostic accuracy by identifying active inflammation, thereby improving the diagnosis, treatment, and management of patients with IPF.<sup>22</sup> Some limited information on HRCT for IPF in the dog is available (Figure 77-2). Video-assisted thoracoscopic lung biopsy has been found to be comparable to open-chest lung biopsy in terms of morbidity and mortality in humans, but has distinct advantages in terms of postoperative care and complications.<sup>32</sup> This technique may prove to be useful for diagnosis of IPF in dogs in the future.

Bronchoscopy and bronchoalveolar lavage (BAL) may be useful tests in canine IPF because they may allow exclusion of chronic bronchitis, which is the major differential diagnosis.<sup>4,5</sup> The limited data on BAL fluid cytology in affected dogs makes assessment of the utility of this diagnostic test difficult. In the majority of cases of canine IPF the BAL samples are normal or have low to moderate mixed populations of inflammatory cells.<sup>4</sup> In human IPF, BAL lymphocytosis is documented in a proportion of patients, and there have been reports that such individuals respond better to therapy.<sup>22,28,33,34</sup> The prognosis further improves if the patient has HRCT results suggestive of an active inflammatory process.

### Pathological and Histopathological Findings

The pathological characteristics of paraquat poisoning in dogs are well described but there is little information on the pathology of IPF. Paraquat poisoning results in pro-

gressive and irreversible lung fibrosis, which appears to be preceded by alveolar epithelial detachment and alveolar macrophage activation and recruitment, followed by extensive fibroblast proliferation and laying down of excess collagen.<sup>7,35</sup>

Information on the pathology of canine and feline IPF is sparse. The changes are nonspecific and therefore easily ascribed to a number of etiological factors, particularly viral infections and toxicoses.<sup>13</sup> On gross pathology, the lungs tend to be firm, heavy, and noncollapsible.<sup>5,6,13</sup> Associated right ventricular changes have also been noted (e.g., right ventricular hypertrophy and dilatation). In the limited histopathology reports of IPF in the dog and cat to date, the major finding has been extensive but patchy alveolar fibrosis (Figure 77-3).<sup>4-6,13,14</sup> Additional findings include epithelial cell hyperplasia, localized areas of squamous metaplasia, variable degrees of chronic interstitial inflammation predominantly involving lymphocytes and macrophages, and localized areas of emphysema and peri-arterial fibrosis.<sup>4-6,14</sup> Giant cells, similar to epithelial syncytia, have been reported in three cases, but no viral inclusion bodies have yet been identified.<sup>5,13</sup>

IPF/CFA in humans is divided into two broad histopathological categories.<sup>22</sup> The less common form is known as desquamative interstitial pneumonitis (DIP), and has close similarities to the recent report of feline CFA.<sup>6</sup> DIP mainly involves a lymphocytic cellular reaction with minimal fibrosis and is believed to be either an early form of IPF or a distinct and separate clinical entity. It is also the most amenable to therapy with glucocorticosteroids. Usual interstitial pneumonitis (UIP) is the most common form of IPF/CFA in humans and consists of a mixed inflammatory and fibrosis pattern with a distinctive peripheral distribution.<sup>22</sup> UIP is comparable to the form of IPF reported in the dog.<sup>4,5</sup> The locally extensive nature of the lung pathology, as opposed to widespread diffuse disease, is also comparable between human and canine patients.<sup>4,36</sup>

## Management and Monitoring

Often decisions are made not to treat humans with IPF because of the unpredictability of progression of the disease and the poor response to current therapeutic regimens.<sup>37,38</sup> However, some authors question this approach, suggesting that it impedes progress in the diagnosis, management, and treatment of IPF.<sup>28</sup>

The medical treatment of IPF in the dog relies on glucocorticoids (prednisolone) and bronchodilators.<sup>4</sup> There is anecdotal clinical evidence that this drug combination may be beneficial in some cases, but exact figures or data from controlled studies are not available.<sup>4</sup> In human IPF prednisolone is widely used and appears to be beneficial in a number of cases. DIP patients are more responsive to glucocorticoids, reflecting the active inflammatory nature of the condition.<sup>28</sup> Up to 60% of DIP patients respond favorably to such treatment.<sup>39</sup> In the more common UIP where there is extensive fibrosis, glucocorticoids are less effective, which is not surprising because these drugs do not have any effects on the mechanisms of fibrosis.<sup>28</sup> Additional approaches to drug therapy in human patients include immunosuppressive and cytotoxic drugs (e.g., azathioprine and cyclophosphamide). However, convincing data that their use in combination with prednisolone results in a better outcome compared to prednisolone alone are lacking.<sup>28,40,41</sup> Of the two (azathioprine or cyclophosphamide), adjunctive therapy with azathioprine appears to give a marginal improvement over prednisolone therapy alone.<sup>41</sup>

Theoretically, drugs such as colchicine that have antifibrotic activity should be of benefit in IPF. Some studies in human IPF suggested that colchicine was at least as beneficial as prednisolone therapy in terms of clinical improvement and survival, but is a much more benign drug with minimal side effects.<sup>38,42</sup> A more recent study, however, suggests colchicine has no appreciable effect on survival compared to no therapy, and low dose prednisolone therapy gives the best survival outcome.<sup>43</sup> Colchicine inhibits fibroblast proliferation and thereby decreases the rate of collagen synthesis rather than affecting collagen gene transcription.<sup>44</sup> It also has weak inhibitory effects on the release of profibrotic cytokines (e.g., IL-6, TNF- $\alpha$ , IL-1, PDGF, and TGF- $\beta$ ) from inflammatory cells and suppresses production of macrophage-derived growth factor and fibronectin.<sup>44</sup> Through these various mechanisms colchicine should theoretically slow the rate of progression of fibrosis but will not reverse it. The author has no experience in the use of colchicine in IPF dogs, but it may have future applications in this condition.

There is also increasing interest in the development of antifibrotic drugs that either directly affect fibroblast proliferation and function or interfere with the production or activity of profibrotic cytokines. These drugs include cytokine-specific antibodies (e.g., anti-TNF- $\alpha$ ), interferon- $\gamma$ , niacin, taurine, pirfenidone, platelet activating factor antagonists, hydroxyproline analogs, and relaxin,<sup>21,38,45</sup> but clinical trial data on their efficacy in the treatment of IPF are not yet available. Lastly, single lung

transplantation is an option in human patients with life-threatening illness.<sup>46,47</sup>

## Outcome and Prognosis

With the limited data available it is difficult to provide accurate outcome information and prognosis guidelines for IPF in the dog. In one study of IPF in 29 West Highland white terriers, the median age of onset of clinical signs was 9 years, with a median survival of 15.5 months and a range of 3 to 41 months.<sup>4</sup> The effect of therapy could not be evaluated. Because some dogs survived up to or greater than 3 years, considering the late age of onset (diagnosis), some dogs might live close to their expected life-span. This compares with IPF in humans where the mean age of presentation in one study was 54 years, with a median survival of approximately 5 years.<sup>23</sup> Survival times in humans are best in young patients, especially if they are female,<sup>23</sup> whereas the presence of right-sided cardiomegaly and right axis deviation, suggestive of cor pulmonale, are poor prognostic indicators.<sup>23</sup> Fourteen of 29 cases of IPF in the dog had radiographic evidence of cor pulmonale, but its relationship to survival was not reported.<sup>4</sup>

Human patients with DIP have a much better outcome, with median survival up to 12 years.<sup>28,39</sup> In 20% of DIP patients spontaneous resolution can occur, and this again raises the possibility that DIP may be a separate clinical entity. Outcome in human patients might also be a function of level of care in that IPF patients referred to a specialist interstitial lung clinic have a median survival time significantly greater than those referred to a general respiratory clinic.<sup>47</sup> However, this difference is not seen with patients over 60 years of age. Whether or not specialist intervention in canine IPF would improve survival is not known. Because of the late age onset of clinical signs and the slow progression of the disease, many owners delay presenting their dogs until the disease is well advanced. It is conceivable that more rapid intervention and diagnosis might improve outcome and survival in dogs with IPF.

## REFERENCES

- Schwartz DA, Van Fossen DS, Davis CS et al: Determinants of progression in idiopathic pulmonary fibrosis, *Am J Respir Crit Care Med* 149:444-449, 1994.
- Hasleton PS: Fibrosing alveolitis. In Hasleton PS, editor: *Spencer's pathology of the lung*, ed 5, New York, 1996, McGraw-Hill.
- King TE, Cherniak RM, Schwarz MI: Idiopathic pulmonary fibrosis and other interstitial diseases of unknown etiology. In Murray JF, Nadel JA, editors: *Textbook of respiratory medicine*, ed 2, Philadelphia, 1994, WB Saunders.
- Corcoran BM, Cobb M, Martin MWS et al: Chronic pulmonary disease in West Highland white terriers, *Vet Rec* 144:611-616, 1999.
- Corcoran BM, Dukes-McEwan J, Rhind S et al: Idiopathic pulmonary fibrosis in a Staffordshire bull terrier with hypothyroidism, *J Small Anim Pract* 40:185-188, 1999.
- Rhind SM and Gunn-Moore, DA: Desquamative form of cryptogenic fibrosing alveolitis in a cat, *J Compar Pathol* 123:226-229, 2000.
- Darke PGG, Gibbs C, Kelly DF et al: Acute respiratory distress in the dog associated with paraquat poisoning, *Vet Rec* 100:275-277, 1977.

8. O'Sullivan SP: Paraquat poisoning in the dog, *J Small Anim Pract* 30:361-364, 1989.
9. Crawford MA, Robertson S, Miller R: Pulmonary complications of Cushing's syndrome: Metastatic mineralization in a dog with high-dose chronic corticosteroid therapy, *J Am Anim Hosp Assoc* 23:85-87, 1987.
10. Phillips S, Barr S, Dykes N et al: Bronchiolitis obliterans with organizing pneumonia in a dog, *J Vet Intern Med* 14:204-207, 2000.
11. Bonagura JD, Hamlin RL, Gaber CE: Chronic respiratory disease in the dog. In Kirk RW, Bonagura JD, editors: *Kirk's current veterinary therapy*, ed 10, Philadelphia, 1989, WB Saunders.
12. Martin MWS, Corcoran BM: Diseases of the lung parenchyma. In Price CJ, Sutton JB, editors: *Cardiorespiratory diseases of the dog and cat*, Oxford, 1997, Blackwell Scientific.
13. Cogan DC, Carpenter JL: Diffuse alveolar injury in two dogs, *JAVMA* 194:527-530, 1989.
14. Schiefer B, Hurov L, Seer G: Pulmonary emphysema and fibrosis associated with polyarthritis in a dog, *JAVMA* 164:408-413, 1974.
15. Scott J, Johnston I, Britton J: What causes cryptogenic fibrosing alveolitis? A case control study of environmental exposure to dust, *British Med J* 310:1015-1017, 1990.
16. Egan JJ, Stewart JP, Hasleton PS et al: Epstein-Barr virus replication within pulmonary epithelial cells in cryptogenic fibrosing alveolitis, *Thorax* 50:1234-1239, 1995.
17. Egan JJ, Woodcock AA, Stewart JP: Viruses and idiopathic pulmonary fibrosis, *Europ Resp J* 10:1433-1437, 1997.
18. Stewart JP, Egan JJ, Ross AJ et al: The detection of Epstein-Barr virus DNA in lung tissue from patients with idiopathic pulmonary fibrosis, *Am J Respir Crit Care Med* 159:1336-1341, 1999.
19. Rodeman HP, Binder A, Guven N et al: The underlying cellular mechanism of fibrosis, *Kidney International* 49(Suppl 54):S32-S36, 1996.
20. Martinet Y, Menard O, Valliant P et al: Cytokines in human lung fibrosis, *Arch Toxicol* (Suppl 18):127-139, 1996.
21. Zhang K, Garaee-Kermani M, McGarry B et al: TNF- $\alpha$ -mediated lung cytokine networking and eosinophil recruitment in pulmonary fibrosis, *J Immunol* 158:954-959, 1997.
22. Chan-Yeung M, Muller NL: Cryptogenic fibrosing alveolitis, *Lancet* 350:651-656, 1997.
23. Turner-Warwick M, Burrows B, Johnson A: Cryptogenic fibrosing alveolitis: Clinical features and their influence on survival, *Thorax* 35:171-180, 1980.
24. Corcoran BM, Luis-Fuentes V, Clarke CJ: Chronic tracheobronchial syndrome in 8 dogs, *Vet Rec* 130:485-487, 1992.
25. Padrid PA, Hornof WJ, Kurpershoek CJ et al: Canine chronic bronchitis: A pathophysiological evaluation of 18 cases, *J Vet Intern Med* 4:172-180, 1990.
26. Wheeldon EB, Pirie HM, Fisher EW et al: Chronic bronchitis in the dog, *Vet Rec* 94:466-471, 1974.
27. Brownlie SE: A retrospective study of diagnosis of 109 cases of canine lower respiratory disease, *J Small Anim Pract* 31:371-376, 1990.
28. Egan JJ, Woodcock AA: Does the treatment of cryptogenic fibrosing alveolitis influence prognosis? *Resp Med* 90:127-130, 1996.
29. Johnston IDA, Prescott RJ, Chalmers JC et al: British Thoracic Society study of cryptogenic fibrosing alveolitis: Current presentation and initial management, *Thorax* 52:38-44, 1997.
30. Agusti C, Xaubet A, Agusti AGN et al: Clinical and functional assessment of patients with idiopathic pulmonary fibrosis: Results of a 3-year follow-up, *Eur Resp J* 7:643-650, 1994.
31. Wells AU, DuBois RM: Prediction of disease progression in idiopathic pulmonary fibrosis, *Eur Resp J* 7:637-639, 1994.
32. Mouroux J, Clary-Meinesz C, Padovani B et al: Efficacy and safety of videothoroscopic lung biopsy in the diagnosis of interstitial lung disease, *Eur J Cardio-Thoracic Surg* 11:22-26, 1997.
33. Watters LC, Schwarz MI, Cherniack RM et al: Idiopathic pulmonary fibrosis: Pretreatment bronchoalveolar lavage cellular constituents and their relationships with lung histopathology and clinical response to therapy, *Am Rev Respir Dis* 135:696-704, 1987.
34. Haslam PL, Turton CWG, Lukoszek A et al: Bronchoalveolar lavage fluid cell counts in cryptogenic fibrosing alveolitis and their relation to therapy, *Thorax* 35:328-339, 1980.
35. Hampson ECGM, Pond SM: Ultrastructure of canine lung during the proliferative phase of paraquat toxicity, *Brit J Exper Pathol* 69:57-68, 1988.
36. Wallace WAH, Lamb D: Cryptogenic fibrosing alveolitis: A clinicopathological entity, *Curr Diag Pathol* 3:27, 1996.
37. Meier-Sydow J, Weiss SM, Buhl R et al: Idiopathic pulmonary fibrosis: Current clinical concepts and challenges in management, *Semin Resp Crit Care Med* 15:77-96, 1994.
38. Raghu G: Idiopathic pulmonary fibrosis: A need for treatment with drugs other than corticosteroids—a role for antifibrotic agents? *Mayo Clinic Proceedings* 72:285-287, 1997.
39. Carrington CB, Gaensler EA, Coutu RE et al: Natural history and treated course of usual and desquamative interstitial pneumonia, *New Eng J Med* 298:801-809, 1978.
40. Johnson MA, Kwan S, Snell NJC et al: Randomized controlled trial comparing prednisolone alone with cyclophosphamide and low dose prednisolone in combination in cryptogenic fibrosing alveolitis, *Thorax* 44:280-288, 1989.
41. Raghu G, Depaso WJ, Cain K et al: Azathioprine combined with prednisolone in the treatment of idiopathic pulmonary fibrosis: A prospective double-blind, randomized, placebo controlled clinical trial, *Am Rev Resp Dis* 144:291-296, 1991.
42. Douglas WW, Ryu JH, Bjoraker JA et al: Colchicine versus prednisone as treatment of usual interstitial pneumonia, *Mayo Clinic Proceedings* 72:201-209, 1997.
43. Douglas WW, Ryu JH, Schroeder DR: Idiopathic pulmonary fibrosis: Impact of oxygen and colchicine, prednisone, or no therapy on survival, *Am J Respir Crit Care Med* 161:1172-1178, 2000.
44. Entzian P, Schlaak M, Seitzer U et al: Anti-inflammatory and antifibrotic properties of colchicine: Implications for idiopathic pulmonary fibrosis, *Lung* 175:41-51, 1997.
45. Nicod LP: Recognition and treatment of idiopathic pulmonary fibrosis, *Drugs* 55:555-562, 1998.
46. Egan JJ, Hasleton PS: Cryptogenic fibrosing alveolitis: Diagnosis and treatment, *Hosp Med* 59:364-368, 1998.
47. Lok SS: Interstitial lung disease clinics for the management of idiopathic pulmonary fibrosis: A potential advantage to patients, *J Heart Lung Transplant* 18:884-890, 1999.

15. Wilsman N, Morrison W, Farnum C et al: Microtubular protofilaments and subunits of the outer dynein arm in cilia from dogs with primary ciliary dyskinesia, *Am Rev Respir Dis* 135:137-143, 1987.
16. Carrig C, Suter P, Ewing G et al: Primary dextrocardia with situs inversus, associated with sinusitis and bronchitis in a dog, *J Am Vet Med Assoc* 164:1127-1134, 1974.
17. Hoover J, Howard-Martin M, Bahr R: Chronic bronchitis, bronchiectasis, bronchiolitis, bronchiolitis obliterans, and bronchopneumonia in a rottweiler with primary ciliary dyskinesia, *J Amer Anim Hosp Assoc* 25:297-304, 1989.
18. Watson P, Herretage M, Sargas D: Primary ciliary dyskinesia in Newfoundland dogs, *Vet Rec* 143:484, 1998.
19. Roperto F, Saviano R, Guarino G: Atypical basal bodies in a cat with immotile-cilia syndrome, *J Submicrosc Cytol Pathol* 26:565-567, 1994.
20. Roperto F, Brunetti A, Saviano L et al: Morphologic alterations in the cilia of a cat, *Vet Pathol* 33:460-462, 1996.
21. Killingsworth C, Slocombe R, Wilsman N: Immotile cilia syndrome in an aged dog, *J Am Vet Med Assoc* 12:1567-1571, 1987.
22. Toal R, Edwards D: Mucociliary scintigraphy. In Berry C, Daniel G, editors: *Handbook of veterinary nuclear medicine*, Raleigh, NC, 1996, North Carolina State University.
23. Norris C, Samii V: Clinical, radiographic, and pathologic features of bronchiectasis in cats: 12 cases (1987-1999), *J Am Vet Med Assoc* 216:530-534, 2000.

## CHAPTER 51

# Bronchiectasis

Carol R. Norris

**B**ronchiectasis is defined as a pathological destruction of the elastic and muscular components of the bronchial wall leading to chronic abnormal dilation and distortion of the bronchi.<sup>1</sup> A variety of congenital and acquired conditions have been described in humans, dogs, and cats that lead to a cycle of chronic airway infection and inflammation and resulting bronchiectatic changes.<sup>2-6</sup> Damage to the epithelial cells lining the airways induces squamous metaplasia and ciliary loss, which leads to impairment of the mucociliary apparatus.<sup>2</sup> Clearance of both normal and abnormal pulmonary secretions is dependent on transport of mucus and associated particulate materials by the ciliated epithelial cells of the mucociliary apparatus. Dysfunction of the mucociliary apparatus allows pooling of mucus, exudate, and microbes in the distal airways. Obstruction of the airways can occur due to accumulation of mucus, hemorrhage, inflammatory cells, and necrotic tissue; or due to a mass effect from neoplasia or enlarged lymph nodes.<sup>2</sup> Secondary infection stimulates a host inflammatory response, creating a vicious cycle of further damage to the airway walls.<sup>7-9</sup> Neutrophil lysosomal enzymes (e.g., elastase, collagenase, and cathepsin G) and oxygen radicals play a role in this damage,<sup>1,4</sup> as does the recruitment and activity of other inflammatory cells such as macrophages, T cells, and eosinophils.<sup>10</sup>

Reversible dilation of the bronchi has been described in acute pulmonary diseases in humans (e.g., pneumonia, tracheobronchitis, and atelectasis) and must be differentiated from true bronchiectasis.<sup>1</sup> True bronchiectasis is permanent; this fact has important implications in the management of the condition. Reversible or pseudo-bronchiectasis has also been described in the dog.<sup>11</sup>

### *Etiology*

Bronchiectasis may be congenital or may develop secondary to acquired disease, with the latter etiology being much more common. In humans, congenital causes of bronchiectasis include congenital anatomical defects (e.g., developmental arrest of the tracheo-bronchial tree or cartilage deficiency), immunodeficiency states (e.g., panhypogammaglobulinemia; antibody subclass deficiency; and defects of neutrophil adhesion, respiratory burst and chemotaxis), cystic fibrosis,  $\alpha_1$ -antitrypsin deficiency, and primary ciliary dyskinesia.<sup>1,6,12-14</sup> In dogs, bronchiectasis is a common sequela of primary ciliary dyskinesia,<sup>15</sup> and markedly dilated bronchi have been seen in dogs with bronchial cartilage aplasia<sup>16</sup> and bronchial hypoplasia.<sup>17</sup> Bronchiectasis was detected by thoracic radiography in a 10-month-old miniature dachshund with *Pneumocystis carinii* pneumonia,<sup>18</sup> an infection affecting dogs of this breed less than 1 year of age. Recently, these dogs were found to have a primary immunodeficiency called common variable immunodeficiency (CVID).<sup>19</sup> Despite the young age of the dogs affected, CVID is considered an acquired or adult onset deficiency of B and T cells.<sup>19</sup> Congenital bronchiectasis was reported in a cat with bronchial dysgenesis,<sup>20</sup> and computed tomographic evidence of bronchiectasis was found in a cat with presumptive primary ciliary dyskinesia.<sup>21</sup>

Acquired causes of bronchiectasis in humans include diseases that cause bronchial obstruction (e.g., asthma, chronic bronchitis, panbronchiolitis, neoplasia, foreign body, hilar lymphadenopathy, recurrent aspiration pneumonia, and broncholiths) and necrotizing or suppurative

pneumonia.\* In dogs, acquired bronchiectasis usually develops as a result of eosinophilic bronchitis, chronic bronchitis, bronchiolitis, or bronchopneumonia.<sup>2,3,24-30</sup> Interestingly, although allergic bronchitis (feline asthma) and chronic bronchitis are common clinical disorders in the cat, bronchiectasis is rarely found in association with these diseases. In studies evaluating cats with bronchial disease, thoracic radiographic evidence of bronchiectasis was not reported in any cat.<sup>31,32</sup> Histologic evidence of bronchiectasis was not detected in an experimental model of feline asthma.<sup>33</sup> In a recent retrospective study evaluating cats with a histological diagnosis of bronchiectasis, only 12 cases were found over a 12-year period.<sup>5</sup> Although bronchiectasis in the cat is a rare sequela to bronchopulmonary disease, the most commonly identified underlying diseases included chronic bronchitis and bronchiolitis, neoplasia, and bronchopneumonia.<sup>5</sup> Bronchiectasis was also reported in a cat with miliary broncholithiasis.<sup>34</sup>

## Clinical Presentation

Most dogs and cats with bronchiectasis are middle age or older, consistent with the higher incidence of acquired versus congenital bronchiectasis. In one study, 92% of dogs were age 7 years or older,<sup>3</sup> and in another, the mean age was 7 years (range 2 to 17 years).<sup>25</sup> A study of cats with bronchiectasis reported a mean age of 12 years (range 7 to 16 years).<sup>5</sup> There appear to be breed predispositions for American cocker spaniel dogs and Siamese cats.<sup>3,5,25</sup> No sex predisposition has been reported in dogs, but a trend for male overrepresentation was noted in cats.<sup>5</sup>

Clinical signs associated with bronchiectasis likely reflect the underlying disease process. In humans these signs include chronic cough; purulent or mucopurulent sputum production; wheezing; dyspnea; recurrent fever; hemoptysis; and, in advanced stages, anorexia and weight loss.<sup>1,14,23</sup> Clinical signs in dogs include cough; gag; tachypnea; dyspnea; and, occasionally, fever.<sup>2,35,36</sup> In the retrospective study of bronchiectasis in cats, only 5 of 12 cats had clinical signs referable to the respiratory system (i.e., cough, tachypnea, and dyspnea).<sup>5</sup> Four of the cats had chronic respiratory symptoms (range 1 to 8 years duration).

## Diagnostic Tests

There are two key components in the diagnostic evaluation of patients with bronchiectasis. First, the dilated airways must be recognized and localized because this pathologic process by itself is responsible for ongoing bronchopulmonary inflammation. Second, the underlying disease process that led to the development of bronchiectasis must be identified. Bronchiectasis can be detected by survey thoracic radiography, bronchography, high resolution computed tomography (HRCT), bronchoscopy, and

histology. In humans, HRCT is considered the gold standard because it is highly sensitive and noninvasive.<sup>1,6</sup> The utility of HRCT to specifically demonstrate bronchiectatic airway changes in dogs and cats has not been evaluated to date, aside from a single case report in a cat with presumptive primary ciliary dyskinesia.<sup>21</sup>

Different radiographic patterns can be seen in patients with bronchiectasis. The major forms include cylindrical, saccular, cystic, and varicose bronchiectasis.<sup>2,11</sup> Cylindrical bronchiectasis appears as dilated bronchi with nontapering ends of approximately the same diameter that terminate in consolidated or atelectatic lung tissue.<sup>2,11</sup> This form tends to affect the larger, thick-walled bronchi. Saccular bronchiectasis has the appearance of a cluster of grapes and results from circumscribed sacculations of bronchial walls at their terminal end, separated by inflamed or indurated lung tissue.<sup>2,25</sup> In contrast to saccular bronchiectasis, which affects the intermediately-sized bronchi, cystic bronchiectasis is believed to be a severe form of saccular bronchiectasis that involves terminal bronchi.<sup>2</sup> The varicose form of bronchiectasis consists of beaded, widened bronchi with irregular contours.<sup>11</sup> Most cases of bronchiectasis in dogs and cats are of the cylindrical form, with saccular bronchiectasis being the next most common form.<sup>5,25</sup> Cystic bronchiectasis has been described in the dog but not in the cat.<sup>2,5</sup> Varicose bronchiectasis has not been reported in either dogs or cats.

Thoracic radiography is also useful in determining whether bronchiectasis is focal or diffuse. In the retrospective study of cats with bronchiectasis,<sup>5</sup> thoracic radiography demonstrated a nearly equal distribution of focal and diffuse lesions; this was similar to one report in dogs<sup>3</sup> but contradictory to another study that found the diffuse form of bronchiectasis to be more common.<sup>25</sup> Focal lesions tend to correspond to the presence of solitary masses (e.g., neoplasms) or regional infection (e.g., aspiration pneumonia) causing localized obstruction. Diffuse lesions are usually seen with generalized inflammatory processes such as chronic bronchitis, bronchiolitis or bronchopneumonia. Thoracic radiographs should be thoroughly examined for the presence of other underlying disease processes.

Survey thoracic radiography may not be a sensitive test for bronchiectatic changes because imaging of the bronchial walls is dependent on inflammation and fibrosis of the airways, conditions typical of advanced disease.<sup>25</sup> In humans, thoracic radiography has been shown at times to be unremarkable in the early stages of disease. In both dogs and cats, bronchiectasis has been documented by other diagnostic modalities (e.g., histology) in patients with normal thoracic radiography.<sup>24,37</sup>

The technique for bronchography has been previously described in small animals,<sup>36,38</sup> and this tool has been used successfully to document and localize bronchiectasis in the dog.<sup>36</sup> Visual examination of the airways using bronchoscopy can also help in the recognition of bronchiectatic lesions. Bronchoscopy has the advantages of being able to grossly visualize the airways for evidence of an obstructive lesion and enabling collection of samples for cytological examination and culture.

\*References 1, 6, 9, 12, 14, 22, and 23.





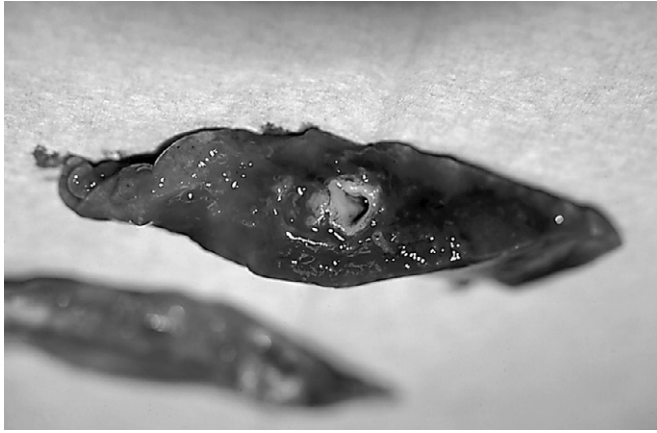

**Figure 51-1.** A lung biopsy from a dog demonstrating a grossly dilated airway (bronchiectasis) with intraluminal mucopurulent exudate. This dog had severe diffuse bronchiectasis secondary to chronic eosinophilic bronchitis.



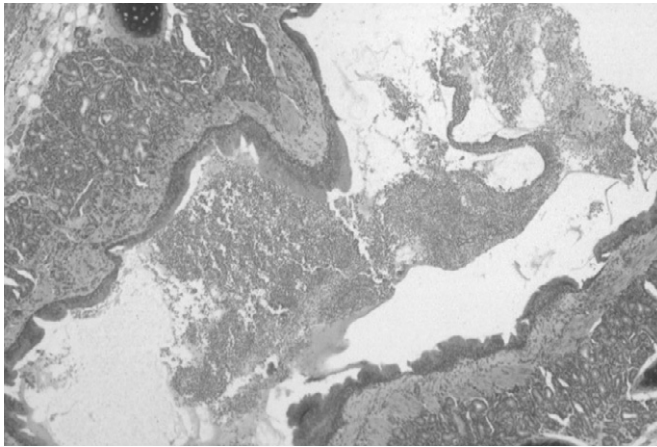

**Figure 51-2.** A histologic specimen of the lung from a cat with bronchiectasis secondary to bronchopulmonary dysplasia. Note the widely dilated airway with accumulation of intraluminal cells (neutrophils). Hematoxylin and eosin stain; 40 $\times$ . (Courtesy of Stephen M. Griffey, University of California, Davis).

Gross examination of bronchiectatic airways reveals prominent dilation and luminal filling with purulent secretions (Figure 51-1). Histological examination of the lungs reveals dilation of the affected airways and various degrees of airway wall remodeling with granulation tissue and fibrosis. Microscopically, the lumen of the airways is usually filled with mucus, proteinaceous material, and inflammatory cells (Figure 51-2).<sup>1,2,4</sup> The types and quantity of cellular infiltrates in the lung parenchyma are dependent on the underlying cause of disease. Inflammation in the peribronchial tissues is common.<sup>1,2,4</sup>

Ancillary tests used in the diagnosis of bronchiectasis in humans include sputum examination and pulmonary function testing.<sup>7,8,13</sup> These tests are not routinely employed in the diagnosis of bronchiectasis in dogs or cats.

## Treatment

Because bronchiectasis is irreversible, the goal of therapy is to control clinical signs and slow the progression of disease.<sup>1</sup> Patients with focal bronchiectasis are the exception; in these animals' surgical removal of the affected lung lobe may be curative.<sup>1,2,39</sup> Most cases of bronchiectasis in dogs and cats are acquired secondary to an underlying disease. Addressing the primary pathological process is vital to attempt to halt the progression of destruction of the bronchial walls. Treatment of recurrent bacterial infections (ideally based on culture and sensitivity) is critical in breaking the cycle of the host inflammatory response to microorganisms and further damage to the bronchial walls. Airway humidification may help loosen secretions and avoid inspissation and subsequent airway obstruction.<sup>1,2</sup> If the underlying disease is inflammatory (e.g., chronic bronchitis, canine idiopathic eosinophilic bronchitis, or feline asthma), anti-inflammatory drugs such as corticosteroids are indicated. However, systemic corticosteroids must be administered with caution because of the risk of further infection. A beneficial role of inhaled steroids has been shown in humans with bronchiectasis<sup>10</sup>; similar studies using metered dose inhaled steroids delivered through a valved holding chamber\* are warranted in dogs and cats with inflammatory airway disease.

## Prognosis

In humans, bronchiectasis can lead to bronchopneumonia, pulmonary hemorrhage, bronchiolitis obliterans and emphysema, chronic respiratory insufficiency, and cor pulmonale.<sup>1</sup> Focal bronchiectasis treated with surgical lobectomy is associated with a good prognosis.<sup>2</sup> The prognosis for patients with diffuse bronchiectasis depends on the underlying disease process, the severity of pulmonary lesions and their resultant clinical manifestations, and the response to antimicrobial and/or anti-inflammatory therapy.

## REFERENCES

1. Swartz M: Bronchiectasis. In Fishman A, editor: *Fishman's pulmonary diseases and disorders*, ed 3, New York, 1998, McGraw-Hill.
2. Hamerslag K, Evans S, Dubielzig R: Acquired cystic bronchiectasis in the dog: A case history report, *Vet Radiol* 23:64-68, 1982.
3. Hawkins E, Ferris K, Berry C: Risk factors and objective radiographic criteria associated with bronchiectasis in dogs, *Proceedings 15th ACVIM Forum* 688, 1997.
4. Dungworth D: The respiratory system. In Jubb K, Kennedy P, Palmer N, editors: *Pathology of domestic animals*, ed 4, Orlando, FL, 1993, Academic Press.
5. Norris C, Samii V: Clinical, radiographic, and pathologic features of bronchiectasis in cats: 12 cases (1987-1999), *J Am Vet Med Assoc* 216:530-534, 2000.
6. Pasteur M, Helliwell S, Houghton S et al: An investigation into causative factors in patients with bronchiectasis, *Am J Respir Crit Care Med* 162:1277-1284, 2000.

\*OptiChamber,<sup>®</sup> Respironics, Cedar Grove, NJ.

7. Wilson C, Jones P, O'Leary C et al: Systemic markers of inflammation in stable bronchiectasis, *Eur Respir J* 12:820-824, 1998.
8. Tsang K, Ho P, Lam W et al: Inhaled fluticasone reduces sputum inflammatory indices in severe bronchiectasis, *Am J Respir Crit Care Med* 158:723-727, 1998.
9. Keistinen T, Saynajakangas O, Tuuponen T et al: Bronchiectasis: An orphan disease with a poorly-understood prognosis, *Eur Respir J* 10:2784-2787, 1997.
10. Gaga M, Bentley A, Humbert M et al: Increases in CD4+ lymphocytes, macrophages, neutrophils and interleukin 8 positive cells in the airways of patients with bronchiectasis, *Thorax* 53:685-691, 1998.
11. Suter P: Lower airway and pulmonary parenchymal diseases, *Thoracic diseases of the dog and cat*, Wettswil, Switzerland, 1984, PF Suter.
12. Robbins S: *Robbins' pathologic basis of disease*, ed 4, Philadelphia, 1989, WB Saunders.
13. De Gracia J, Rodrigo M, Morell F et al: IgG subclass deficiencies associated with bronchiectasis, *Am J Respir Crit Care Med* 153:650-655, 1996.
14. Marwah O, Sharma O: Bronchiectasis: How to identify, treat and prevent, *Postgrad Med* 97:149-159, 1995.
15. Morrison W, Wilsman N, Fox L et al: Primary ciliary dyskinesia in the dog, *J Vet Int Med* 1:67-74, 1987.
16. Voorhout G, Goedegebuure S, Nap R: Congenital lobar emphysema caused by aplasia of bronchial cartilage in a Pekinese puppy, *Vet Pathol* 23:83-84, 1986.
17. Anderson W, King J, Flint T: Multifocal bullous emphysema with concurrent bronchial hypoplasia in two aged Afghan hounds, *J Comp Path* 100:469-473, 1989.
18. Lobetti R, Leisewitz A, Spencer J: *Pneumocystis carinii* in the miniature dachshund: Case report and literature review, *J Sm Anim Pract* 37:280-285, 1996.
19. Lobetti R: Common variable immunodeficiency in miniature dachshunds affected with *Pneumocystis carinii* pneumonia, *J Vet Diagn Invest* 12:39-45, 2000.
20. LaRue M, Garlick D, Lamb C et al: Bronchial dysgenesis and lobar emphysema in an adult cat, *J Am Vet Med Assoc* 197:886-888, 1990.
21. Roperto F, Brunetti A, Saviano L et al: Morphologic alterations in the cilia of a cat, *Vet Pathol* 33:460-462, 1996.
22. Bradford J, De Camp P: Bronchiectasis, *Surg Clin N Amer* 46:1485-1492, 1966.
23. Nicotra M, Rivera M, Dale A et al: Clinical, pathophysiologic and microbiologic characterization of bronchiectasis in an aging cohort, *Chest* 108:955-961, 1995.
24. Norris CR, Griffey SM, Samii VF et al: Comparison of results of thoracic radiography, cytologic evaluation of bronchoalveolar lavage fluid and histologic evaluation of lung specimens in dogs with respiratory tract disease: 16 Cases (1996-2000), *JAVMA* 218(9):1456-1461, 2001.
25. Myer W, Burt J: Bronchiectasis in the dog: Its radiographic appearance, *J Am Vet Rad* 14:3-11, 1973.
26. Kirchner B, Port C, Magnoc T et al: Spontaneous bronchopneumonia in laboratory dogs infected with untyped *Mycoplasma* spp, *Lab Anim Sci* 40:625-628, 1990.
27. O'Brien J: Chronic bronchitis in the dog, *Vet Annual* 14:125-128, 1973.
28. Padrid P, Hornof W, Kurpershoek C et al: Canine chronic bronchitis, *J Vet Int Med* 4:172-180, 1990.
29. Clercx C, Peeters D, Snaps F et al: Eosinophilic bronchopneumopathy in dogs, *J Vet Intern Med* 14:282-291, 2000.
30. Brownlie S: A retrospective study of diagnosis in 109 cases of canine lower respiratory disease, *J Sm Anim Pract* 31:371-376, 1990.
31. Dye J, McKiernan B, Rozanski E et al: Bronchopulmonary disease in the cat: Historical, physical, radiographic, clinicopathologic and pulmonary functional evaluation of 24 affected and 15 healthy cats, *J Vet Int Med* 10:385-400, 1996.
32. Moise N, Wiedenkeller D, Yeager A et al: Clinical, radiographic, and bronchial cytologic features of cats with bronchial disease: 65 cases (1980-1986), *J Am Vet Med Assoc* 194:1467-1473, 1989.
33. Padrid P, Snook S, Finucane T et al: Persistent airway hyperresponsiveness and histologic alterations after chronic antigen challenge in cats, *Am J Respir Crit Care Med* 151:184-193, 1995.
34. Allan G, Howlett C: Miliary broncholithiasis in a cat, *J Vet Med Assoc* 162:214-216, 1973.
35. Hoover J, Howard-Martin M, Bahr R: Chronic bronchitis, bronchiectasis, bronchiolitis, bronchiolitis obliterans, and bronchopneumonia in a rottweiler with primary ciliary dyskinesia, *J Am Anim Hosp Assoc* 25:297-304, 1989.
36. Douglas S, Hall L: Bronchography in the dog, *Vet Rec* 72:901-903, 1959.
37. Edwards D, Patton C, Bemis D et al: Immobile cilia syndrome in three dogs from a litter, *J Am Vet Med Assoc* 183:667-672, 1983.
38. Bishop E, Medway W, Archibald J: Radiological methods of investigating the thorax of small animals, including a technique for bronchography, *N Am Vet* 36:477-483, 1955.
39. Agasthian T, Deschamps C, Trastek V et al: Surgical management of bronchiectasis, *Ann Thorac Surg* 62:976-980, 1996.

## CHAPTER 52

# Chronic Bronchitis in Dogs

Ned F. Kuehn

### *Definition and Etiology*

Chronic bronchitis is essentially an incurable disease of insidious onset usually seen in middle age or older dogs of the small breeds. It is characterized clinically by a chronic, persistent cough and characterized pathologically by chronic inflammation of the airways, as well as

mucus hypersecretion.<sup>1</sup> The cough is usually productive with gagging, but because dogs do not expectorate, the production of excess mucus may be difficult to recognize. Chronic bronchitis in humans is defined as chronic or recurrent excessive mucus secretion in the bronchial tree, occurring on most days for at least 3 months of the year during at least 2 years. The diagnosis is made in ab-

sence of other specific pulmonary diseases such as cancer, pneumonia, and tuberculosis.

Because of their shorter lifespans, the definition is modified somewhat for dogs.<sup>2</sup> Chronic bronchitis in dogs is defined as a condition of chronic or recurrent excessive mucus production in the bronchial tree for at least 2 consecutive months in the preceding year, and manifested clinically by chronic coughing. As in man, the chronic hypersecretion of bronchial mucus is not attributable to other lung disease. Therefore, the diagnosis of chronic bronchitis requires fulfillment of three major criteria:

1. Chronic cough
2. Evidence of excessive mucus or of mucus hypersecretion
3. Exclusion of other chronic cardiorespiratory diseases (e.g., congestive heart failure, chronic bacterial pneumonia, pulmonary neoplasia, parasitism, and fungal pneumonia). In dogs, coexisting diseases (e.g., congestive heart failure and airway collapse) may be present and may complicate the diagnosis and treatment of chronic bronchitis.

The most common functional sequela of chronic bronchitis is chronic airflow obstruction, which is generally referred to as chronic obstructive pulmonary disease (COPD).<sup>3</sup>

### *Pathophysiology and Pathogenesis*

Chronic bronchitis is characterized pathologically by excessive viscid mucus or mucopus (mucopurulent matter) in the tracheobronchial tree.<sup>3</sup> The viscid mucus contains a large number of neutrophils and macrophages admixed with varying amounts of cellular debris and edema fluid. Smaller bronchi are often occluded by thick mucus plugs. The bronchial mucosa is usually hyperemic, thickened, and edematous. Polypoid proliferations often project from the mucosa into the bronchial lumen. Patchy pneumonia is a complicating factor in about one quarter of the dogs. Emphysema is a much less important lesion in the dog than in humans, and is primarily confined to the edges of the lung lobes.

It is generally accepted that the development of chronic bronchitis is the result of a vicious cycle of airway damage and patient response. The airways are protected in health by a set of pulmonary defense mechanisms that includes normal ciliary action, normal quantity and quality of mucus, efficient collateral ventilation, and an efficient cough mechanism.<sup>4</sup> Persistent infection or chronic inhalation of airborne irritants can result in sustained injury to the bronchial epithelium, stimulating metaplastic transformation of the ciliary epithelium, hyperplasia and hypertrophy of mucus-secreting glands and cells, and hyperemia and cellular infiltration of the bronchial mucosa. Chronic saccular dilatation and destruction of the walls of bronchi and bronchioles (bronchiectasis) may result from long-standing airway inflammation.<sup>1</sup> Once bronchiectatic airway changes occur, they are irreversible. Furthermore, because all these changes impede normal defense mechanisms, bacterial colonization of the airways commonly results. The irre-

versible airway changes associated with bronchiectasis cause severe impairment of mucociliary clearance, which allows for mucus accumulation in the airways and predisposes those animals to recurrent bronchopulmonary infections.

Toy breeds of dogs often develop weakness of the cartilaginous rings of the trachea and major bronchi, resulting in tracheobronchial collapse during expiration and during coughing. Collapse of the major airways impedes expiratory airflow and efficient clearance of mucus from the bronchial tree, exacerbating the clinical condition of patients with chronic bronchitis.

Chronic insult to the bronchial epithelium not only contributes to decreased efficiency of normal pulmonary defense mechanisms but also promotes the development of functional obstruction to intrapulmonary gas flow. Airway diameter is reduced in chronic bronchitis by a combination of the following mechanisms:

- Edema and cellular infiltration of airway walls
- Copious quantities of tenacious intraluminal mucus
- Localized endobronchial narrowing associated with fibrosis of the lamina propria and polypoid proliferations of the mucosa
- Spasticity of bronchial smooth muscles causing reactive airway narrowing (may not be as significant in dogs as in humans)
- Collapse of larger bronchi associated with weakening of the bronchial walls subsequent to chronic inflammatory activity
- Plugging of smaller airways by tenacious mucus
- Obliteration of bronchioles as a result of inflammatory activity
- Emphysema develops following flooding of the alveoli with mucus

Chronic obstructive pulmonary disease is an insidious condition characterized by minimally reversible airflow obstruction that cannot be explained by any specific or infiltrative lung disease but that occurs as an end result of chronic bronchitis. The minimal reversibility of COPD differentiates it from asthma, which is a disease of significant reversibility of airflow obstruction. The small peripheral airways are the predominant sites of irreversible airflow obstruction. The persistent airway inflammation associated with chronic bronchitis is responsible for the development of refractory airflow obstruction.

The small airways normally only contribute a small percentage of total airway resistance because the tremendous number of small airways dramatically increases the total cross-sectional area for gas flow. Disease of small airways, therefore, must be diffuse and extensive before airway resistance is enhanced sufficiently to bring about clinical signs. Dogs normally have extensive interconnections between alveoli and adjacent respiratory bronchioles. Collateral ventilation through these channels allows alveoli primarily served by obstructed bronchioles to continue to be ventilated. One can therefore appreciate that small airway disease in the dog must be remarkably extensive before clinical signs of shortness of breath associated with COPD are observed. In humans, the diagnosis of COPD relies upon quantitative documentation of airflow obstruction by

pulmonary function testing. Enhanced airway resistance and a decline in maximum expiratory airflow rate are characteristic findings. Because pulmonary function testing is not widely available in veterinary medicine, the diagnosis of COPD is usually determined on the basis of clinical and radiographic findings. Extensive obstruction of small airways primarily manifests clinically as expiratory dyspnea. Gas trapping in COPD occurs with premature closure of the small airways during expiration. In advanced cases of COPD, gas trapping may occur during quiet breathing, resulting in a barrel-chested appearance of some patients. Hyperinflation of the lung fields is seen radiographically.

Patients with advanced chronic bronchitis and COPD develop maldistribution of ventilation in relation to blood flow through the lung. This ventilation-perfusion inequality occurs because ventilation is universally reduced within the lung in relationship to blood flow. Chronic hypoxemia stimulates erythropoiesis, resulting in mild to moderate erythrocytosis (secondary polycythemia). The overall increase in airway resistance associated with advanced chronic bronchitis increases the work of breathing and intensifies the hypoxemic state. Vasoconstriction of the pulmonary arteries occurs in response to hypoxemia. This pulmonary hypoxic vasoconstrictor response causes an increase in pulmonary vascular resistance and pulmonary artery pressure. Chronic pulmonary hypertension may lead to right ventricular heart failure (cor pulmonale).

### *Epidemiology, Risk Factors, and Environmental Influences*

The causes of chronic bronchitis are poorly understood in the dog, and usually remain unknown in individual patients. The major difficulty in determining the cause of chronic bronchitis is because the disease is detectable only in its advanced stages. This is largely because chronic bronchitis has an insidious onset and lengthy pathogenesis, and the diagnosis is largely based on a descriptive clinical definition.

The three etiologic factors in man considered most important for the hypersecretion of mucus in the bronchial tree are smoking, atmospheric pollution, and infection. Chronic exposure to sulfur dioxide (SO<sub>2</sub>), a common atmospheric pollutant, causes mucus hypersecretion, bronchial mucus gland hypertrophy, bronchiectasis, and emphysema in dogs.<sup>5</sup> Box 52-1 lists several possible causes of chronic bronchitis in dogs.

### *Historical Findings, Clinical Signs, and Progression*

Chronic bronchitis is most commonly seen in middle age to older (age greater than 5 years) smaller breeds of dogs (e.g., terriers, poodles, and cocker spaniels); however, the diagnosis should not be overlooked in large breed

#### **BOX 52-1** **Possible Causes of Chronic Bronchitis in Dogs**

##### **Atmospheric Pollution**

##### **Passive Smoking**

Chronic exposure to smoke in poorly ventilated confined spaces

##### **Respiratory Tract Infections**

Chronic fungal infection

Chronic bacterial infection

- *Bordetella bronchiseptica*
- *Mycoplasma spp.*

Viral infection

- Canine distemper virus
- Adenovirus (types 1 and 2)
- Herpesvirus

Parasites

- *Filaroides milksi*; *Filaroides herthi*
- *Crenosoma vulpis*
- *Capillaria aerophila*
- *Dirofilaria immitis*

##### **Genetic or Acquired Defects**

$\alpha_1$ -antitrypsin deficiency

Mucociliary defects

Immunodeficiency

##### **Hypersensitivity (Allergic) Lung Disease**

dogs.<sup>6</sup> Clinical signs usually seen in patients with chronic bronchitis include:

- Persistent, intractable, productive cough with gagging and production of sputum, which is typically swallowed and thus difficult to document
- Cough may be unproductive, resonant, harsh, hacking during the day and productive during the evening or early morning hours
- Paroxysmal cough precipitated by exercise or excitement
- Obesity
- Cyanosis, collapse, exhaustion, and exercise intolerance
- Pronounced sinus arrhythmia
- Expiratory dyspnea
- Varying periods of remission followed by exacerbation of coughing (exacerbations may be in association with changes in weather, particularly cold weather)
- Systemic signs of illness may be seen during severe exacerbations or episodes of bronchopneumonia.<sup>7</sup>

The clinical diagnosis of chronic bronchitis requires fulfillment of three major criteria: (1) chronic cough on most days for at least 2 consecutive months during the preceding year; (2) evidence of excessive mucus or mucopus hypersecretion; and (3) exclusion of other chronic respiratory diseases.<sup>8</sup> The first two criteria may easily be established with a thorough and accurate history. The third criterion is established only after an exhaustive examination for other causes of chronic cough and dyspnea.

The most important differential diagnoses that must be ruled out are cardiac diseases (typically chronic mitral regurgitation), chronic bacterial pneumonia, pulmonary neoplasia, foreign body bronchitis, hypersensitivity airway disease, dirofilariasis, pulmonary parasites, fungal pneumonia, dysphagia, and megaesophagus.

The physical examination typically does not contribute significantly to the patient evaluation. Diligent auscultation of the chest is important because cardiac diseases (e.g., chronic mitral regurgitation or cor pulmonale) and pulmonary diseases (e.g., tracheal collapse or pneumonia) are often present as coexisting problems or secondary complications in patients with chronic bronchitis. Lung sounds may be normal or abnormal depending on the degree of airway involvement. Pan-inspiratory crackles and expiratory wheezes are the most commonly heard adventitious (abnormal) breath sounds. In those dogs with coexisting collapse of the intrathoracic trachea, an end-expiratory snap (click) may be heard during coughing or forced expiratory efforts. Nevertheless, it must be stressed that many dogs with chronic bronchitis have normal auscultation findings.

Dogs with severe obstructive lung disease also may show evidence of hyperinflation (barrel-chested appearance), a pronounced expiratory effort, and a prolonged expiratory phase of respiration. The presence of increased respiratory effort during the expiratory phase of breathing should be considered a significant clinical finding because chronic bronchitis is the only common respiratory disorder in dogs to cause expiratory dyspnea.

## Differential Diagnosis

Chronic bronchitis is a diagnosis based on clinical exclusion of other chronic respiratory diseases. The presence of coexisting cardiopulmonary disease may, however, complicate the diagnosis of chronic bronchitis. Chronic respiratory diseases associated with either cough or exercise intolerance, or both, that should be excluded include congestive heart failure, tracheal collapse, hypersensitivity (allergic) lung disease, parasitic lung disease, dirofilariasis, neoplastic lung disease, eosinophilic or lymphomatoid granulomatosis, pneumonia, lung lobe abscess, foreign body, lung lobe torsion, diaphragmatic hernia, pleural space disease (e.g., hemothorax, chylothorax, pneumothorax, neoplasia), neuromuscular diseases with secondary aspiration pneumonia (e.g., megaesophagus, myasthenia gravis), laryngeal paralysis, and mediastinal disease (e.g., pneumomediastinum, neoplasia).

## Diagnostic Tests

Since the diagnosis of canine chronic bronchitis is largely based on the history of chronic cough, diagnostic tests are performed to rule out other causes of chronic cough. A complete blood count (CBC), serum biochemical profile, and urinalysis are indicated if systemic dis-

ease is suspected. In dogs with respiratory abnormalities only, a CBC can be valuable, although it is often normal. An increased white blood cell count may indicate the presence of bronchopneumonia, whereas eosinophilia may suggest an allergic or parasitic pneumonitis. Arterial blood gas analysis may be indicated in some patients with severe obstructive lung disease. An increased  $\text{Paco}_2$  due to hypoventilation is a grave finding that denotes the onset of ventilatory failure associated with increased work of breathing. All dogs with chronic cough from heartworm endemic areas should have an antigen test (or similar tests) performed to rule out dirofilariasis. A fecal examination (standard flotation and Baermann) should be performed to rule out the presence of lung parasites, if suspected.

Good quality thoracic radiographs are essential to rule out other causes of chronic cough or to disclose complicating conditions such as pneumonia, bronchiectasis, and cardiac disease. Thoracic radiographs from dogs with nonobstructive chronic bronchitis usually show bronchial wall thickening or generalized increased airway-oriented interstitial density or both (Figure 52-1). Bronchial wall thickening is recognized by “doughnut” shadows and “tram lines,” which arise from either end-on or longitudinal projections of thickened bronchial walls, respectively. The existence of alveolar infiltrates may indicate concurrent pneumonia or pulmonary edema. Many dogs, however, have normal appearing lung fields; thus the finding of normal thoracic radiographs should not rule out the diagnosis of chronic bronchitis.

The presence of a mild to moderate peribronchial pattern in the thoracic radiograph of an older dog is significant and should not be dismissed as a change compatible with age. Peribronchial and interstitial densities in thoracic radiographs of older dogs have been shown to correlate with significant histologic abnormalities.<sup>9</sup> Likewise, similar changes in the chest radiograph of an older human would be considered a significant sign of peribronchial pathology.

Dogs with obstructive chronic bronchitis (e.g., chronic bronchitis and chronic obstructive pulmonary disease) have radiographic evidence of pulmonary hyperinflation in addition to bronchial wall thickening and a generalized increase in airway oriented interstitial density. Pulmonary hyperinflation is recognized by hyperlucency and enlargement of the lung fields, and by caudal displacement and flattening of the diaphragm. Bronchopneumonia and bronchiectasis may arise as complications of chronic bronchitis. Superimposed bronchopneumonia is recognized radiographically by patchy alveolar infiltrates. Bronchiectasis is identified by saccular or cylindrical dilation of bronchi.

Bronchoalveolar lavage or tracheal wash to collect material for cytology and microbiology should be considered in all dogs suspected of having chronic bronchitis. It is definitely indicated in any dog with chronic bronchitis that has an acute exacerbation of clinical signs. Bronchopulmonary cytology in dogs with chronic bronchitis typically reveals excess mucus with either normal or hyperplastic bronchial epithelial cells; and increased



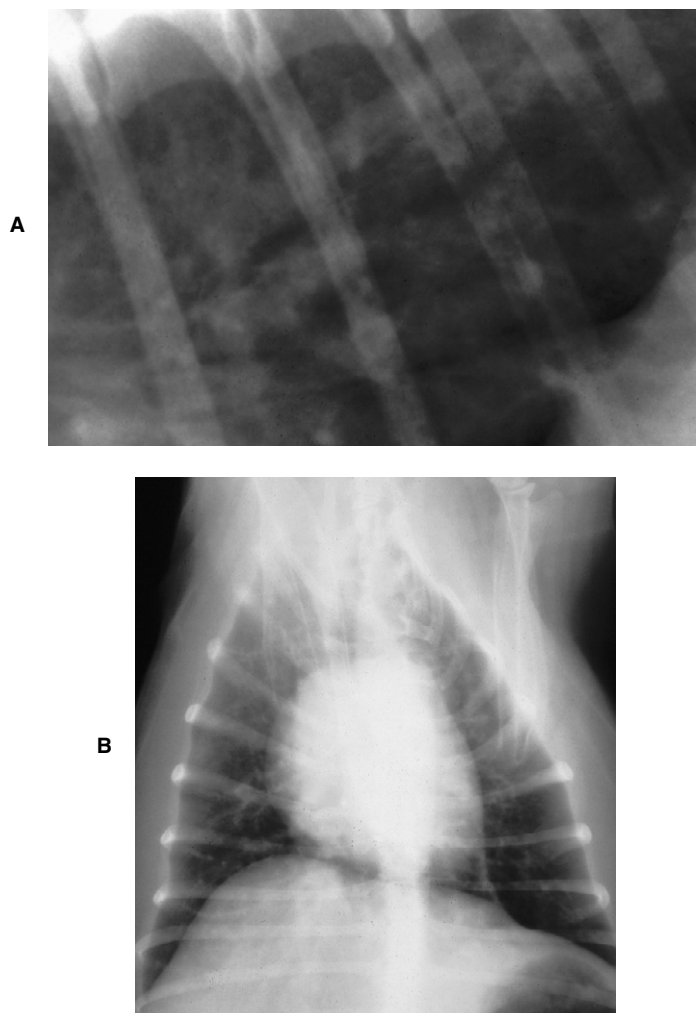

**Figure 52-1.** **A**, Close-up view of the dorsocaudal lung lobes on a lateral thoracic radiograph. **B**, Ventrodorsal view of the same thorax. Both views are from a dog with nonobstructive chronic bronchitis and show bronchial wall thickening and a generalized increase in airway-oriented interstitial density.

numbers of macrophages, goblet cells, neutrophils, and lymphocytes. Purulent material characterized by increased neutrophils with engulfed bacteria indicates an associated bronchial infection or bronchopneumonia. The presence of large numbers of eosinophils may suggest an underlying hypersensitivity disorder or parasitic disease.

Microbiological culture and sensitivity testing of the fluid obtained during bronchoalveolar lavage or tracheal wash may be indicated to rule out secondary bacterial infection. The airways and lungs of healthy dogs are commonly inhabited by a variety of bacterial flora.<sup>10,11</sup> Growth of small numbers of bacteria on culture does not necessarily imply the presence of infection. In many dogs with chronic bronchitis, bacteria cultured from the airways or lungs merely reflect innocuous colonization rather than infection. Tracheobronchial culture and sensitivity testing



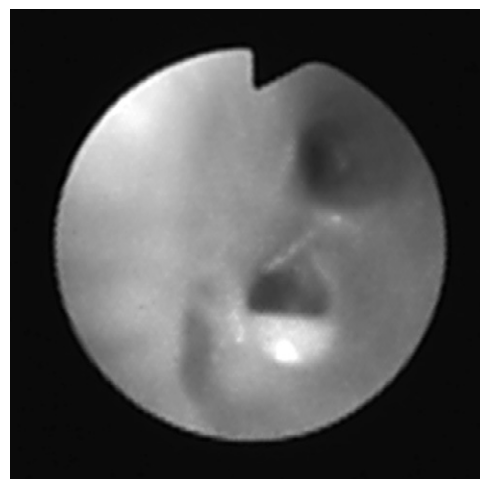

**Figure 52-2.** Excessive, thick, tenacious mucus may be found in strands or small plaque-like accumulations within the airways. Small airways may be occluded by mucus plugs.

is indicated in newly diagnosed dogs with chronic bronchitis that have radiographic or bronchoscopic evidence of bronchiectasis, and in dogs with an acute exacerbation of previously stable chronic bronchitis. In most of these situations, bronchopulmonary cytology supports the presence of infection based on the findings of intracellular bacteria or the toxic appearance of neutrophils. For the culture results to be meaningful it is essential that sample material for tracheobronchial culture and sensitivity testing is obtained from the lower airways and not the pharynx. The most common isolates are *Bordetella bronchiseptica*, *Streptococcus* spp., *Pasteurella* spp., *Escherichia coli*, *Pseudomonas* spp., and *Klebsiella* spp.

Bronchoscopy may be a useful procedure in helping to establish a clinical diagnosis of chronic bronchitis, especially in dogs lacking the typical radiographic findings of the disease. Bronchoscopy is also valuable in obtaining representative samples from the deeper airways for cytology and culture. The airways of dogs with chronic bronchitis are characterized by erythema and a roughened granular appearance.<sup>3</sup> The mucosa often appears thickened, irregular, and edematous. Occasionally polypoid or nodular proliferations are seen projecting into the bronchial lumen. Excessive thick tenacious mucus may be found in strands or small plaque-like accumulations within the airways. Small airways may be occluded by mucus plugs (Figure 52-2). Collapse of the dorsal tracheal membrane into the lumen of the airway is commonly observed in dogs with chronic bronchitis and indicates the presence of concurrent tracheal collapse. Principal bronchial collapse may be observed in some patients during passive tidal exhalation. These patients typically have a worse prognosis than those without evidence of principal bronchial collapse. Saccular and irregular dilation of secondary or tertiary bronchi indicates the presence of bronchiectasis.

## Pathological and Histopathological Findings

Because chronic bronchitis is largely a clinical diagnosis, tissue biopsy is not required for confirmation. Fibrosis; edema; and cellular infiltration of the lamina propria by lymphocytes, plasma cells, macrophages, and neutrophils are seen histopathologically. A significant proportion of the tracheobronchial wall is occupied by mucous glands. There is both an increase in size and number (hypertrophy) of mucous glands, in addition to an overall increase (hyperplasia) in the number of epithelial goblet cells.<sup>12</sup> Focal ulceration, loss of cilia, and squamous metaplasia of the bronchial epithelium is also found. Extremely severe cases may have medial hypertrophy of the small pulmonary arteries and muscularization of the pulmonary arterioles,<sup>13</sup> associated with right ventricular hypertrophy as a result of chronic hypoxic pulmonary hypertension.

Bronchopulmonary cytology of deep lung samples obtained via bronchoalveolar lavage typically reveals excess mucus, with either normal or hyperplastic bronchial epithelial cells; and a preponderance of nondegenerate neutrophils.<sup>14</sup> Increased numbers of macrophages, goblet cells, and lymphocytes may be present. Bronchial casts of airway mucus (Curschmann's spirals) are sporadically recovered in lavage fluid samples. The presence of increased numbers of neutrophils does not necessarily indicate the presence of bacterial infection. Bacterial infection is not a clinical problem in many dogs with chronic bronchitis. The presence of large numbers of degenerate neutrophils or neutrophils with engulfed bacteria supports the presence of secondary bacterial bronchitis or bronchopneumonia.

Occasionally, dogs with chronic bronchitis have increased numbers of eosinophils in lavage fluid; this may indicate concurrent systemic hypersensitivity or parasitism by gastrointestinal parasites or ectoparasites, underlying hypersensitivity lung disease, or the stage of disease. Increased numbers of eosinophils may be recovered from humans with acute exacerbation of chronic bronchitis, signifying that noninfectious irritants, viruses, and *Mycoplasma* spp. should be considered as possible causes of acute inflammation.<sup>15</sup>

## Management and Monitoring

The structural alterations in airway anatomy associated with chronic bronchitis are not readily reversible, if at all. Bronchiectasis, tracheobronchial collapse, and emphysema are permanent, irreversible changes that complicate the management of these patients. Because this disease is essentially incurable, client education is very important. There should be an understanding by the client of the natural history of the problem and the goals of therapy.

Therapy is based on an assessment of the nature and severity of the individual animal's problems. Basically, management of patients with chronic bronchitis is divided into five major categories:

1. Avoidance of exacerbating factors and control of body weight
2. Relief of airway obstruction and inflammation
3. Control of cough
4. Control of infection
5. Oxygen therapy

Factors initiating chronic bronchitis are rarely identified. If an offending agent is identified and exposure continues, cure is rarely achieved and control is simply more difficult. In the unusual situation where exposure to the initiating factors can be curtailed, there are reduced airway inflammatory changes and return of the airway anatomy towards normal. It is recommended that dogs with chronic bronchitis be kept in a clean, cool environment. Exposure to inhaled irritants (e.g., oven and household cleaners, dust or smoke, heat, and humidity) should be avoided. If concurrent airway collapse is present, events promoting stress or excitement should be avoided to reduce paroxysmal bouts of coughing. These dogs, as well as those with marked tracheal sensitivity for cough, should be fitted with a harness rather than a collar.

Many dogs with chronic bronchitis are overweight. The excessive accumulation of extrathoracic, intrathoracic, and intraabdominal fat restricts the respiratory system and thereby decreases lung volume.<sup>3</sup> Obesity decreases thoracic wall compliance, increases the work of breathing, and increases intraabdominal pressure on the diaphragm. A low resting lung volume is present, predisposing the animal to small airway closure, which thereby decreases the efficiency of normal pulmonary defense mechanisms and reduces pulmonary ventilation. Weight reduction improves ventilation, promotes increased exercise capability, enhances arterial oxygenation, and reduces stress on the cardiovascular system. In some dogs, a significant improvement in clinical signs is seen with weight loss alone.

Relief of airway obstruction is generally accomplished by patient-specific combinations of three types of therapy: antiinflammatory medications, bronchodilator medications, and treatments that promote removal of accumulated airway secretions.

Antiinflammatory therapy is the most important aspect of treatment of chronic bronchitis. Chronic bronchial inflammation results in mucus hypersecretion, mucosal bronchial wall thickening, and variable degrees of airway smooth muscle constriction. Weeks to months of therapy may be required to achieve a reduction in airway inflammation, and in some instances control of airway inflammation is never attained.

Because most cases of canine chronic bronchitis do not have a defined cause, the primary basis of medical treatment is to control airway inflammation. Glucocorticoids appear to benefit dogs with chronic bronchitis, presumably by alleviating chronic airflow obstruction by reducing airway inflammation and mucus production, and by decreasing cough by diminishing stimulation of airway sensory nerves responsible for initiating cough.<sup>7,14</sup> Glucocorticoids are the most effective drugs and form the basis of chronic therapy for managing dogs with chronic bronchitis. However, glucocorticoids should not be given to patients with secondary bronchopulmonary infection.

Studies to determine the specific bioavailability of the various glucocorticoid preparations for lung tissue have not been established in the dog. In humans, hydrocortisone seems to have the greatest penetrability for lung tissue, followed by methylprednisolone and prednisone. Oral or parenteral glucocorticoid therapy is typically used in dogs. Many adverse side effects can develop with chronic oral or parenteral glucocorticoid therapy. Short-acting glucocorticoids such as prednisone and prednisolone are associated with fewer side effects than the long-acting preparations such as dexamethasone, methylprednisolone, and triamcinolone. Inhaled glucocorticoid therapy is preferred in human medicine because it allows direct absorption of the drug into the lung and diminishes systemic side effects; however, this route of administration is not feasible for many canine patients.

A 10- to 14-day therapeutic trial using oral prednisone or prednisolone at a dosage of 0.5 to 1 mg/kg every 12 hours is initially recommended. If remission of clinical signs is induced, the dosage should be reduced by half every 10 to 14 days. The dosage of medication should gradually be reduced to the absolute minimum required to maintain improvement of clinical signs (i.e., reduction in cough and improved exercise tolerance). Prolonged alternate or every third day therapy is beneficial in some patients. If the sole administration of prednisone or prednisolone does not bring about significant clinical improvement, combination therapy with a bronchodilator such as albuterol should be undertaken. After 2 to 4 months of maintenance therapy, an attempt should be made to gradually stop treatment entirely. Some dogs may not have worsening of clinical signs for months after stopping therapy. Glucocorticoid therapy should be reinstated using the guidelines above if exacerbation of disease is observed.

The use of nonsteroidal antiinflammatory drugs has not been evaluated in the treatment of dogs with chronic bronchitis. While thromboxane TXA<sub>2</sub> and prostacyclins PGF<sub>2</sub> and PGD<sub>2</sub> cause bronchoconstriction under experimental conditions, they are not considered at this time to play an important role in the pathogenesis of bronchoconstriction in dogs with chronic bronchitis.

Bronchodilators are widely prescribed in humans to relieve bronchoconstriction associated with chronic bronchitis. Their use in dogs with chronic bronchitis is predicated on the assumption that bronchoconstriction is present and is a significant component of airway obstruction. There is evidence to suggest that beta<sub>2</sub>-agonist therapy can increase expiratory airflow, reduce wheezing, increase exercise tolerance, reduce cough, and partially resolve radiographic changes when given to some dogs with chronic bronchitis.<sup>7</sup> However, it is difficult to confirm the presence and reversibility of bronchoconstriction in a given dog with chronic bronchitis because pulmonary function tests such as tidal breathing flow volume loops are not widely used. Despite this limitation, probably all dogs with chronic bronchitis should be given the benefit of trial therapy with bronchodilators. The efficacy of bronchodilator therapy should be judged in terms of clinical improvement because relatively few dogs with chronic bronchitis have reversible bron-

choconstriction. The sole use of bronchodilators is not advised in dogs that demonstrate clinical improvement with bronchodilator therapy. The inflammatory nature of chronic bronchitis is chronic and progressive, so concurrent use of glucocorticoids is advised.

Beta<sub>2</sub>-agonists (e.g., albuterol and terbutaline) may be the most effective bronchodilator drugs for use in dogs with chronic bronchitis.<sup>7</sup> These drugs also appear to act synergistically with glucocorticoids to control airway inflammation. Therefore, dogs that demonstrate a positive clinical response to beta<sub>2</sub>-agonist therapy may have control of their clinical signs with a reduced dosage of both drugs when given in combination. Beta<sub>2</sub>-agonist therapy should be considered in dogs with exercise intolerance, wheezing on chest auscultation, or failure of adequate response to glucocorticoids. Common side effects of beta<sub>2</sub>-agonists include restlessness and skeletal muscle tremors. These side effects usually resolve within 2 to 5 days of initiating therapy. Albuterol syrup is recommended at a starting dosage of 0.02 mg/kg PO every 12 hours for 5 days. After 5 days, if a positive response to the initial dosage was not appreciated, the dosage may be increased to 0.05 mg/kg PO every 8 to 12 hours providing that the dog is tolerating the medication. If a positive response to therapy is appreciated, the lowest effective dosage of albuterol that minimizes cough and improves exercise tolerance should be found. Should a positive response not be established within 2 weeks of instituting therapy, further bronchodilator treatment will likely not be effective. The effective dosage for terbutaline has not been clearly defined; however, a dosage of approximately 1 mg/kg PO every 12 hours has been recommended.

The methylxanthine derivatives (e.g., theophylline and aminophylline) previously were most commonly used in the management of canine chronic bronchitis.<sup>16</sup> Although the pharmacokinetics of theophylline in the dog are well established,<sup>17</sup> only anecdotal reports address the occasional effectiveness of this drug for dogs with chronic bronchitis. Like beta-agonists, methylxanthine derivatives seem to act synergistically with glucocorticoids to control airway inflammation.<sup>14</sup> Theophylline is reported to cause relaxation of bronchial smooth muscle, increase mucociliary transport rates, stabilize mast cell membranes, decrease bronchovascular leak, and increase contractibility of fatigued diaphragmatic muscle.<sup>14</sup> Adverse side effects of methylxanthines are likely related to adenosine antagonism and include gastrointestinal distress, tachycardia, and hyperexcitability. The preferred theophylline preparations for dogs are long-acting, slow-release tablet formulations (Theo-Dur Tablets [Key Pharmaceuticals], 20 mg/kg PO every 12 hours; Slo-Bid Gyrocaps [Rhone-Poilenc Rorer], 20 to 25 mg/kg PO every 12 hours).

Anticholinergic agents (e.g., atropine and ipratropium bromide) are potent bronchodilators.<sup>14</sup> Anticholinergic drugs relax airway smooth muscle and reduce mucus production through blockage of vagal nerve transmission to airway smooth muscle and submucosal gland and goblet cells. Atropine has not proven to be an effective bronchodilator in dogs with chronic bronchitis be-



cause increased vagal tone is only a minor contributing factor to airway narrowing in this disease. Ipratropium bromide is administered only by inhalation and is not at present a practical alternative for dogs.

Some dogs with chronic bronchitis benefit from methods to facilitate removal of accumulated airway secretions. The inhalation of humidified air via steam inhalation or nebulization moistens thick, tenacious bronchial secretions and thereby facilitates their movement from the airways. An ultrasonic nebulizer is best because it produces the very small particles of water needed to penetrate deep in the airways. Aerosol therapy for hospitalized patients may be accomplished by placing a portable nebulizer in an enclosed cage with the animal. A more expensive alternative is the use of an oxygen cage with humidification and temperature controls. Therapy may be attempted at home by compelling the dog to breathe aerosolized vapors from a portable nebulizer. Treatment in either situation requires a minimum of 15- to 30-minute treatments three or four times daily in order to be effective.

Light exercise after aerosol therapy assists in dislodging bronchial mucus and helps open small airways by promoting increased lung volumes associated with a standing posture. Chest physiotherapy is also beneficial following aerosol therapy to aid in dislodging bronchial mucus. Chest percussion (coupage) is achieved by using a cupped hand to generate vibrations on the patient's thoracic wall, and should be performed three or four times daily for 5 to 10 minutes per session. The success of treatment is judged by the induction of a bout of productive coughing following therapy.

Expectorants may be tried to promote removal of bronchial secretions. Theoretically, these drugs enhance the secretion of less viscous bronchial mucus, but their efficacy is questionable. Medications containing a combination of cough suppressants and expectorants should not be used if the cough is productive because an intact cough reflex is desirable to expel bronchial secretions. Mucolytics such as acetylcysteine are drugs capable of breaking the disulfide bonds that are partially responsible for the viscid nature of airway mucus. Unfortunately, aerosolized acetylcysteine is irritating to bronchial epithelium and can trigger bronchoconstriction.<sup>6</sup> Antiinflammatory therapy, maintenance of normal hydration, and aerosol therapy are probably the most beneficial methods to reduce production and viscosity of airway mucoid secretions.

Cough is an important pulmonary defense mechanism. Effective removal of viscid airway secretions is of great importance in patients with chronic bronchitis. Suppression of cough before resolution of inflammation may result in mucus trapping, which may perpetuate airway inflammation. Once clinical signs suggest that inflammation is resolving (e.g., improved exercise tolerance, improved thoracic radiographs, chronic nonproductive cough), cough suppressants may be advantageous to resolve cough because chronic coughing can lead to repeated airway injury and syncope.<sup>6</sup> The use of antitussives should be restricted to those dogs with periods of nonproductive cough, dogs with chronic cough who are unable to sleep, and dogs with chronic cough due to airway collapse. Narcotic antitussives

such as hydrocodone bitartrate and butorphanol are much more effective than over-the-counter anti-tussives such as dextromethorphan. In some dogs, however, dextromethorphan may be effective in controlling cough. The primary side effects of the narcotic antitussives are sedation or drowsiness and constipation. Hydrocodone bitartrate may be given at a dosage of 0.22 mg/kg PO every 6 to 12 hours, or butorphanol at a dosage of 0.05 to 1 mg/kg PO every 6 to 12 hours, both as needed without inducing excessive sedation. Long-term therapy may be required in dogs with severe airway collapse. It is important not to indiscriminately suppress coughing, especially if productive cough or bronchopulmonary infection is present. The cause of an acute exacerbation of cough should be found, if possible, before recommending cough suppressants.

Bacterial infection does not usually play a significant role in the cause or exacerbation of clinical signs in dogs with chronic bronchitis.<sup>14</sup> The signs of bronchial disease typically wax and wane in severity and frequency. Reports describing the therapeutic effect of antibiotics in controlling chronic cough were likely consistent with the waxing and waning nature of untreated cases of chronic bronchitis. Likewise, a positive culture does not necessarily imply infection but may be a result of normal airway contaminants. The use of antibiotics should only be based on demonstrated evidence of bronchial infection. Prompt effective treatment of any bacterial bronchial infection is essential in dogs with chronic bronchitis in order to prevent further perpetuation of airway damage and the development of bronchopneumonia. Culture and sensitivity of lavage fluid from the lungs or lower airways should be considered in dogs with documented evidence of bronchiectasis (either via radiographs or bronchoscopy) or those with an acute exacerbation of symptoms associated with mucopurulent nasal discharge, fever, or radiographic signs of lobar consolidation.

Antibiotic choice should be based on sensitivity results when possible. Broad-spectrum antibiotics are indicated due to the diversity of bacteria commonly isolated in the lung. Lipophilic antibiotics should be employed due to the presence of the blood-bronchus barrier, which limits penetration of many antibiotics into bronchial tissue.<sup>6</sup> Antibiotics of choice include chloramphenicol (50 mg/kg PO every 8 hours), doxycycline (2.5 to 5 mg/kg PO every 12 hours), and enrofloxacin (5 to 10 mg/kg PO every 12 hours or 10 to 20 mg/kg PO every 24 hours); or ciprofloxacin (10 to 20 mg/kg PO every 12 hours or 20 to 40 mg/kg PO every 24 hours). Fluoroquinolones such as enrofloxacin inhibit the metabolism of theophylline, and the combination of the two drugs can result in toxic plasma levels of theophylline.<sup>18</sup> A reduction in the dosage of theophylline by at least 30% is advised if fluoroquinolones are required. Chronic or severe infections may involve various organisms and may require a combination of chloramphenicol, trimethoprim-sulfa (15 mg/kg PO every 12 hours), or clindamycin (11 mg/kg PO every 12 hours) with enrofloxacin or ciprofloxacin to facilitate resolution of the infection.

Oxygen therapy can be used for temporary support during treatment of dogs with severe hypoxemia as a result of acute decompensation of disease or the presence

of severe bronchopneumonia.<sup>3</sup> The inhaled air should be humidified to help liquify tenacious bronchial secretions and prevent drying of the airways. Periodic suctioning of the airways with a soft rubber catheter (if the dog is intubated and receiving temporary ventilatory support) or chest physiotherapy (if the patient is mobile) should be attempted to remove accumulated secretions. Animals receiving oxygen therapy and suffering severe obstructive disease should be frequently monitored for hypoventilation because their hypoxic drive stimulus for respiration may be removed by the inhalation of oxygen rich air.

## Outcome and Prognosis

Chronic bronchitis is a common, progressive, and chronic airway disorder that can often be managed but is essentially incurable. The prognosis is improved when the airway inflammation can be effectively controlled and exposure to environmental respiratory irritants is reduced. Periods of exacerbation, nevertheless, often characterize the chronic, progressive clinical course of disease in these patients. Fortunately, most dogs are only affected by a recurrent cough. All dogs with chronic bronchitis should have periodic examinations to evaluate the effectiveness of any current therapy and to ensure that secondary bronchopulmonary infections are not present.

The major complications associated with chronic bronchitis are the development of COPD, bronchopneumonia, bronchiectasis, and, in severely affected dogs, cor pulmonale. Bronchopulmonary infections should be treated promptly and effectively. Dogs with bronchiectasis should be inspected regularly (every 3 to 6 months) for the development of bronchopneumonia. Cor pulmonale (right heart failure) is a serious consequence of chronically increased pulmonary vascular resistance. This is a direct complication of advanced chronic bronchitis and indicates a grave prognosis for the patient.

## REFERENCES

1. Wheeldon EB, Pirie HM, Fischer EW et al: Chronic respiratory disease in the dog, *J Small An Pract* 18:229, 1997.
2. Prueter JC, Sherding RG: Canine chronic bronchitis. In Spaulding GL, editor: Symposium on respiratory diseases, *Vet Clin North Amer* 15: 1085, 1985.
3. Amis TC: Chronic bronchitis in dogs. In Kirk RW, editor: *Current veterinary therapy*, vol 9, Philadelphia, 1986, WB Saunders.
4. Haschek WM: Response of the lung to injury. In Kirk RW, editor: *Current veterinary therapy*, vol 9, Philadelphia, 1986, WB Saunders.
5. Shore SA, Kariya ST, Anderson K et al: Sulfur-dioxide-induced bronchitis in dogs, *Am Rev Respir Dis* 135:840, 1987.
6. Johnson L: CVT update: Canine chronic bronchitis. In Bonagura JD, editor: *Current veterinary therapy*, vol 13, Philadelphia, 2000, WB Saunders.
7. Padrid PA, Hornof W, Kurperchoek C et al: Canine chronic bronchitis: A pathophysiologic evaluation of 18 cases, *J Vet Intern Med* 4:172, 1990.
8. Pirie HM, Wheeldon EB: Chronic bronchitis in the dog, *Adv Vet Sci Comp Med* 20:253, 1976.
9. Reif JS, Rhodes WH: The lungs of aged dogs: A radiographic-morphologic correlation, *J Am Vet Radiol Soc* 7:5, 1996.
10. Lindsey JO, Pierce AK: An examination of the microbiologic flora of normal lung of the dog, *Am Rev Respir Dis* 117:501, 1978.
11. McKiernan BC, Smith AR, Kissil M: Bacteria isolated from the lower trachea of clinically healthy dogs, *J Am Anim Hosp Assoc* 20:139, 1984.
12. Wheeldon EB, Breeze RG, Pirie HM: Animal model: Chronic bronchitis in dogs, *Am J Path* 96(1):355, 1979.
13. Turk JR, Rantanen NW: Chronic bronchitis, cardiomegaly, and medial hypertrophy of small pulmonary arteries in a dog, *J Small Anim Pract* 23:719, 1982.
14. Padrid P: Diagnosis and therapy of canine chronic bronchitis. In Kirk RW, editor: *Current veterinary therapy*, vol 12, Philadelphia, 1995, WB Saunders.
15. Saetta M, DiStefano A, Maesterelli P et al: Airway eosinophilia in chronic bronchitis during exacerbations, *Am J Respir Crit Care Med* 153:1646, 1994.
16. Papich MG, Bronchodilator therapy. In Kirk RW, editor: *Current veterinary therapy*, vol 9, Philadelphia, 1986, WB Saunders.
17. McKiernan BC, Neff-Davis CA, Koritz GD et al: Pharmacokinetic studies of theophylline in dogs, *J Vet Pharmacol Ther* 4:103, 1981.
18. Intorre L, Mengozzi G, Maccheroni M et al: Enrofloxacin-theophylline interaction: Influence of enrofloxacin on theophylline steady-state pharmacokinetics in the beagle dog, *J Vet Pharmacol Ther* 19:352, 1995.

## CHAPTER 53

# Feline Bronchial Disease/Asthma

Jeff D. Bay • Lynelle R. Johnson

## Definition and Etiology

Feline bronchial disease (feline asthma or bronchitis) is one of the most common respiratory diseases in cats. It is recognized clinically by various combinations of cough, wheeze, exercise intolerance, and respiratory distress and is characterized pathologically by inflammation of the lower airways without an obvious identifiable cause. Young- to middle-age cats are most commonly affected. The Siamese breed may be overrepresented, although cats of any breed are susceptible.

## Pathophysiology and Pathogenesis

Like asthma in humans, the pathophysiology of feline bronchial disease is not altogether known. However, considerable research has been completed on these syndromes in recent decades, and the disease in cats has been better characterized by the use of an experimental model of antigen-induced inflammatory bronchial disease.<sup>1-5</sup> Clinical signs range from intermittent cough to severe respiratory distress; these are attributable to airway obstruction caused by bronchial inflammation, with subsequent smooth muscle constriction, epithelial edema, and mucous gland hypertrophy and hyperactivity.<sup>6-9</sup> These changes are reversible in some cats that have primarily hyperresponsive, inflamed airways; however, chronic inflammation may lead to permanent pathology in other cats and is evidenced by airway fibrosis or emphysema.<sup>10</sup>

Decreased airflow in the small airways is caused by excessive mucus secretion, airway edema, cellular infiltrates, and smooth muscle hypertrophy and constriction. Following Poiseuille's law, airflow through a bronchus or bronchiole is proportional to the radius of the tube raised to the fourth power.<sup>11</sup> Therefore, a 50% reduction in airway luminal size results in a sixteenfold increase in resistance to airflow, and airway mucus, edema, or bronchoconstriction can reduce airway diameter and diminish airflow significantly. Correspondingly, therapy that leads to small increases in airway lumen diameter can dramatically increase airflow and reduce clinical signs.

Severe lower airway obstruction in cats with asthma can lead to lung hyperinflation because they are unable to exhale completely past the narrowed airways, resulting in air trapping. Lung hyperinflation may cause an enlarged, barrel-chested appearance; or can be appreciated by a flattened, caudally-displaced diaphragm and increased pulmonary radiolucency on thoracic radiographs of cats with bronchial disease. Chronic airway inflammation and obstruction in this manner can induce such dramatic intraluminal pressure for significant periods that permanent airway dilation (bronchiectasis) and loss of pulmonary elastic support structures (emphysema) may result. Bronchiectasis and emphysema have been noted radiographically and histopathologically in some cats with chronic bronchial disease.<sup>6,7,10,12</sup> In contrast, complete obstruction of a mainstem bronchus may cause atelectasis of the corresponding lung lobe because air is unable to enter or exit and residual air is resorbed. For unknown reasons, this process seems to affect the right middle lung lobe in cats with bronchial disease more often than other lobes, as noted in radiographic series of these patients.<sup>7,8</sup>

Coughing may be initiated by a variety of factors in cats, including airway compression; the presence of foreign material, noxious gases, tissue, mucus, or fluid in the tracheobronchial tree; airway inflammation; or airway smooth muscle contraction. Cough in cats with bronchial disease may result from stimulation of irritant receptors due to the presence of excess mucus or inflammatory mediators in inflamed and constricted airways. Cough is seen more commonly in cats with airway disease than in those with pulmonary parenchymal disease or congestive heart failure because cough receptors are located in the airways, but not in the alveoli.<sup>13</sup>

Asthma is characterized by localized accumulation of inflammatory cells in the airway, particularly eosinophils and activated lymphocytes. Eosinophils appear to be primary effector cells in the development of asthmatic airway pathophysiology in cats as well as in humans. Highly charged cationic proteins found within eosinophil granules may be released into airways, causing epithelial disruption and sloughing, and smooth muscle hyperreactivity.<sup>14</sup> Studies in mice have shown that local interleukin-5 (IL-5) secretion from activated T

lymphocytes plays a pivotal role in causing migration of activated eosinophils into airways, participating in the pathogenesis of bronchial hyperreactivity and lung damage.<sup>15</sup> These events may also take place in cats with bronchial disease.

Adhesion molecules contribute to selective cellular recruitment responses and permit cell-cell and cell-substratum attachments.<sup>16</sup> Intercellular adhesion molecule-1 (ICAM-1) is found on vascular endothelium and epithelium. Interaction of ICAM-1 with eosinophils is important for cell recruitment to human airways and for the eventual development of bronchial inflammation and hyperresponsiveness.<sup>17</sup> Interactions of intercellular adhesion molecules could be an important target for therapeutic intervention, although the role of these agents in the pathogenesis of feline bronchial disease has not yet been confirmed.

*In vitro* studies have suggested that serotonin, a primary mediator released from feline mast cells, contributes to airway smooth muscle contraction in the cat.<sup>5</sup> Smooth muscle cell responsiveness of tracheal and bronchial smooth muscle tissue from immune-sensitized cats was examined in the presence and absence of serotonin receptor blockade with cyproheptadine. The strength of contraction was attenuated in the presence of cyproheptadine,<sup>5</sup> implicating a role for serotonin in the bronchoconstriction that occurs in this model of antigen-stimulated airway hyperresponsiveness. Whether serotonin plays a role in naturally occurring disease has not been established. In this same study, prevention of leukotriene production with an inhibitor of 5-lipoxygenase had no effect on contraction of airway smooth muscle *in vitro*, suggesting that leukotriene metabolites might not play a role in feline bronchoconstriction.

## Epidemiology and Risk Factors

In human asthma, allergens are risk factors for development and expression of disease, and aeroallergens are also important triggers of the inflammatory process.<sup>18,19</sup> The role of allergens and nonspecific airway irritants in feline bronchial disease is unknown; however, irritants may exacerbate or initiate the inflammation and airway obstruction of asthma. Conditions that might be identified as stimulants of clinical signs in cats with bronchial disease include allergens, air pollution, and aerosolized irritants.

Viral, bacterial, mycoplasmal, or parasitic respiratory tract infections also have the potential to trigger airway inflammation. Viral (e.g., rhinovirus, influenza, and respiratory syncytial virus) respiratory infections are the most common cause of asthma exacerbations in children,<sup>20</sup> and infections early in life may play a role in asthma development.<sup>21</sup> Respiratory infections increase airway hyperresponsiveness, possibly by causing or enhancing bronchial inflammation via stimulation of local cytokine secretion. Some respiratory infections may be protective for the development of asthma in humans, possibly by stimulating a T helper 1 cytokine profile (i.e., gamma interferon) that shifts the balance away

from allergic inflammation.<sup>22</sup> In cats, the relationship between upper respiratory tract infections and asthma remains unclear, although in a recent study, 25% of cats evaluated for signs of asthma had clinical signs consistent with upper respiratory tract infection.<sup>6</sup>

The role of *Mycoplasma* in initiation or exacerbation of clinical signs associated with feline bronchial disease remains speculative. *Mycoplasma* spp. were isolated from airway washings in 4 of 9 cats with bronchial disease,<sup>7</sup> and *Mycoplasma* spp. have not been recovered from the airways of healthy cats.<sup>23,24</sup> If present within the airway, *Mycoplasma* could potentially increase bronchoconstriction and airway edema by prolonging the activity of Substance P. In rodent studies, *Mycoplasma* spp. have been reported to degrade neutral endopeptidase, an enzyme responsible for Substance P degradation.<sup>25,26</sup>

## Historical Findings and Clinical Signs

Clinical signs most often apparent in cats with bronchial disease include a combination of cough, wheeze, and abnormal or difficult respiration. Decreased airflow is responsible for the clinical signs of cough, wheeze, and lethargy. These signs are often chronic or slowly progressive; however, cats with severe exacerbations may present acutely with open mouth breathing, dyspnea, and cyanosis due to bronchoconstriction. Mildly affected cases may only have occasional and brief episodes of bronchoconstriction and cough separated by long periods without symptoms. Exacerbation or induction of clinical signs may occur in association with exposure to potential allergens or irritants such as new litter (possibly perfumed), cigarette or fireplace smoke, perfumed household items (e.g., carpet cleaners, air fresheners, deodorants, and hair spray), dust associated with remodeling, or seasonal pollens. Clinical signs commonly worsen with stress or exercise. Weight loss may be apparent in cats suffering from chronic bronchial disease; however, cats that have restricted activity due to respiratory disease can be overweight.

## Differential Diagnosis

Cough is fairly specific for tracheobronchial disease in the cat because cats with pulmonary edema due to heart disease do not typically cough. Airway foreign bodies are rare but should be ruled out. Pulmonary parasitic infestation with *Paragonimus*, *Aelurostrongylus*, or *Capillaria*, although uncommon, may cause many of the same clinical findings as those present in cats with asthma (e.g., local and peripheral eosinophilic inflammation and bronchoconstriction). Infection with *Bordetella* can lead to upper respiratory tract signs, and occasionally coughing is noted.<sup>27</sup> Parenchymal diseases (e.g., bacterial pneumonia) are relatively uncommon in cats, and cats usually display a less pronounced cough than dogs. Occasionally, cats with chylothorax cough intermittently; however, the cough that occurs with bronchial disease is more frequent. Dyspnea or respiratory distress is common in cats

with acute congestive heart failure and is often found in cats with pleural effusion or pneumothorax. Physical examination findings are helpful in distinguishing among these various disorders.

## Diagnostic Tests

### PHYSICAL EXAMINATION

Many asthmatic cats can appear normal at rest, and thoracic auscultation may be unremarkable. Because bronchial disease is an obstructive disease of the small, lower airways, most affected cats exhibit a prolonged expiratory phase of respiration, and audible wheezes or crackles may be heard with or without the aid of a stethoscope, usually during expiration. Air trapped distal to obstructed airways can lead to diminished thoracic wall compressibility and a barrel-shaped appearance to the chest. Many cats exhibit increased tracheal sensitivity and cough with cervical tracheal palpation.

### BLOODWORK

Approximately 20% of cats with bronchial disease have a peripheral eosinophilia,<sup>6-8</sup> and the likelihood of eosinophilia may increase as disease severity worsens.<sup>6</sup> This finding is not specific however because several other possible diagnoses (e.g., lungworm or heartworm infections, gastrointestinal parasitism, or ectoparasites) may also cause peripheral eosinophilia. A stress leukogram may be apparent. Chronic hypoxemia could potentially cause a compensatory increase in hematocrit, although this is relatively uncommon. Biochemical profiles rarely yield information specific to bronchial disease. Some cats have hyperglobulinemia, suggestive of chronic immunological stimulation. Heartworm antibody and antigen serology is recommended for cats that exhibit respiratory symptoms and reside in a heartworm-endemic region.

### FECAL EXAMINATION

Airway parasitic infestations with *Paragonimus*, *Aelurostrongylus*, or *Capillaria* can occur. Therefore fecal examination, including a flotation with or without centrifugation (to find *Paragonimus* and *Capillaria* eggs), and a Baermann sedimentation (to detect *Aelurostrongylus* first-stage larvae) is recommended as part of the diagnostic work-up.

### RADIOLOGY

Routine thoracic radiographs can be within normal limits in some cats with bronchial disease, and the diagnosis should not be ruled out based solely upon these results. The classic lung pattern in a cat with bronchial disease includes evidence of bronchial wall thickening (doughnuts or railroad tracks) because of airway inflammation (Figure 53-1). Air trapping may also be evident in the peripheral lung fields. Signs suggestive of lung hy-



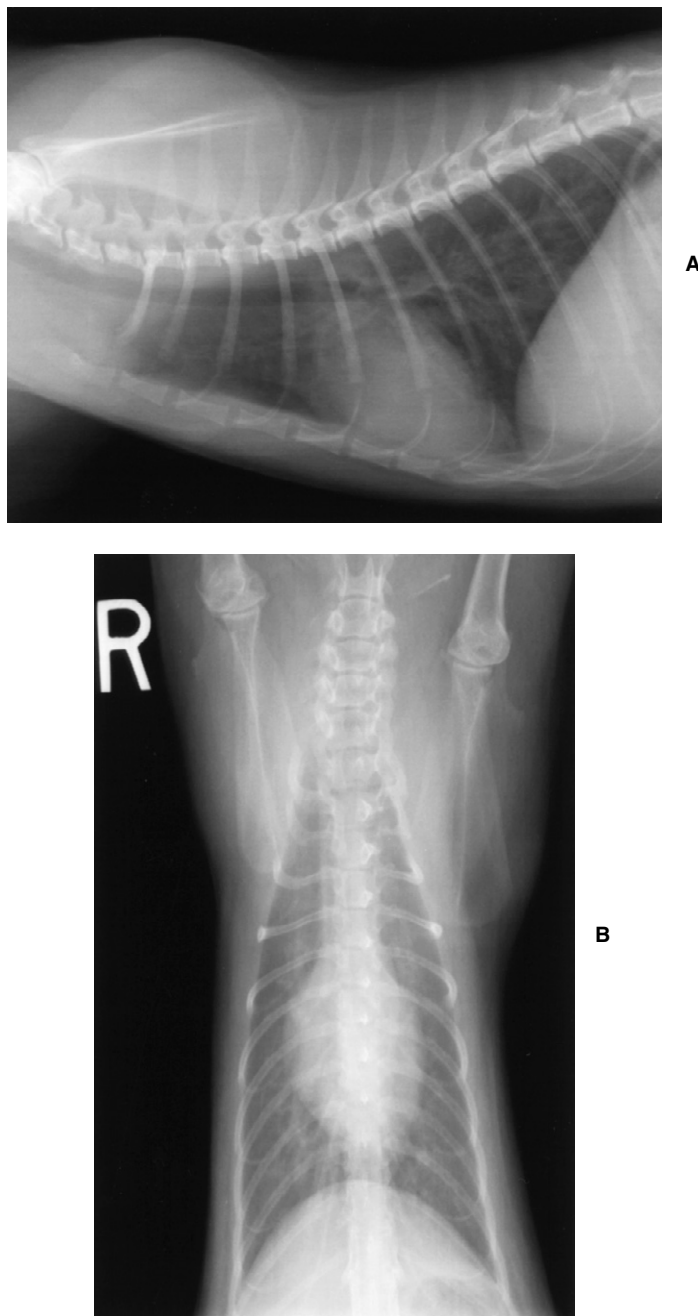

**Figure 53-1.** **A**, Lateral and **B**, ventrodorsal thoracic radiographs of a cat with bronchial disease. Notice the prominent bronchiolar radiographic pattern, especially in the caudal lung fields, seen as multiple doughnuts and railroad tracks.

perinflation and air trapping include increased lucency to the lungs and flattening or caudal displacement of the diaphragm (Figure 53-2). A small percentage of cats may have evidence of right middle lung lobe atelectasis, indicated by opacity in this lobe and a right mediastinal shift.<sup>7,8</sup> Rarely, cats with bronchial disease may develop pneumothorax or rib fractures secondary to chronic airway compromise and respiratory distress.<sup>28</sup>



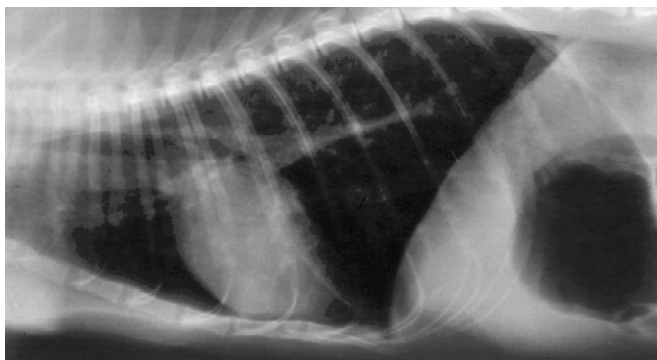

**Figure 53-2.** Lateral thoracic radiograph of a cat with bronchial disease. Notice the lung hyperinflation as evidenced by the flattened, caudally-displaced diaphragm. A gas-filled stomach, caused by aerophagia, can be seen on this view. (Courtesy Dr. John D. Bonagura, The Ohio State University, Columbus, Ohio.)

### ENDOTRACHEAL WASH (ETW)/ BRONCHOALVEOLAR LAVAGE (BAL)

Cytologic examination of airway samples from asthmatic cats generally provides evidence of airway inflammation, with increased numbers of eosinophils and/or neutrophils (Figure 53-3). A preponderance of eosinophils may be found in tracheobronchial washings from healthy cats,<sup>23,29-31</sup> therefore eosinophilic airway washes are not pathognomonic for asthma or bronchial disease. In a recent study, the number of eosinophils and neutrophils in BAL samples of cats with bronchopulmonary disease correlated well with disease severity.<sup>6</sup>

Despite the fact that a role of infectious agents in the pathogenesis of bronchial disease has not been established, aseptically handled samples of ETW or BAL fluid should be submitted for culture of aerobic bacterial and mycoplasmal organisms and for antibacterial susceptibility testing. A mixed population of aerobic bacteria has been cultured from cats with asthma, but similar bacteria can be cultured from the airways of healthy cats, so the significance of a positive culture is unknown at this point.<sup>6</sup> These bacteria may be colonizing the airways rather than causing true pulmonary infection. A positive culture result could be considered more meaningful if a pure culture with a large number of organisms is grown on primary culture plate media (not enrichment broth), or if intracellular bacterial organisms or a preponderance of one type of bacterium are visualized upon ETW or BAL cytology. Since oropharyngeal bacteria can contaminate samples, cytology should be carefully evaluated for the presence of squamous cells, indicating that oropharyngeal contents have likely been deposited in the sample.

Isolation of *Mycoplasma* spp. is difficult and requires specialized growth media. Therefore, before collection of samples, it is recommended that the laboratory be contacted for information on proper submission of airway specimens. The role of *Mycoplasma* in feline respiratory disease remains unknown; however, these species are potentially important because *Mycoplasma* has been cul-



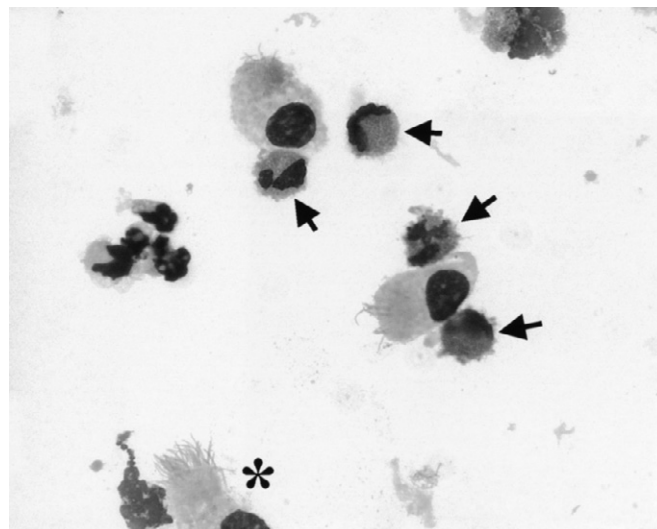

**Figure 53-3.** Photomicrograph of transtracheal wash fluid cytology obtained from the cat described in Figure 53-1. Several ciliated, columnar epithelial cells (\*) are seen, along with many eosinophils (arrows) (100 $\times$ ). The cytological differential count revealed 45% eosinophils and 40% neutrophils, and no evidence of infectious agents.

tured from airways of cats with respiratory disease<sup>7</sup> but not from healthy cats.<sup>23,24</sup>

### PULMONARY FUNCTION TESTS

Pulmonary function testing is commonly utilized in human medicine for the evaluation of respiratory disease, including use in the diagnosis and monitoring of therapeutic response in patients with asthma or chronic bronchitis. Parameters such as vital capacity, airway resistance, total lung capacity, and forced expiratory volume can be measured to evaluate airway disorders and to assess response to therapy.<sup>32</sup> Because patient cooperation with pulmonary function tests is limited in veterinary species, identical evaluations cannot be completed; however, some methods have been developed to examine airway mechanics in anesthetized or awake cats. In awake animals, measurement of flow-volume loops during tidal breathing can be used as a noninvasive means of evaluating pulmonary function. The use of tidal breathing flow volume loops has confirmed that cats with bronchial disease have an increased ratio of expiratory time to inspiratory time, decreased area under the expiratory curve, lower expiratory flow rates, decreased tidal breathing expiratory volumes, and increased mean lung resistance.<sup>33</sup> These changes in resistance during the expiratory phase of respiration are compatible with lower airway obstructive disease.

Additional techniques are being investigated that would allow noninvasive measurements of pulmonary mechanics, and use of a whole-body plethysmograph has proven useful in assessing airway reactivity in normal cats.<sup>34</sup> Application of this technique to cats with bronchial disease would allow confirmation of airway

hyperresponsiveness and quantification of the response to bronchodilators. Other measures of airway responsiveness and pulmonary mechanics require anesthesia and therefore have not been applied to a wide number of clinical cases. However, one study of cats with bronchial disease showed that lung resistance increased with disease severity, providing an objective means for assessment of disease.<sup>6</sup>

## Pathological and Histopathological Findings

Eosinophilic and/or neutrophilic bronchial inflammation with smooth muscle hyperplasia are common histopathological findings in cats with bronchial disease. Hyperplasia and hypertrophy of goblet cells and submucosal glands are also common features, as is subsequent mucus accumulation with inflammatory cellular debris in the bronchial lumen (Figures 53-4 and 53-5). Epithelial erosion can be seen, especially in severe cases. Lobular and bullous emphysema, which may occur as a possible consequence of chronic obstructive airway disease, has been described in a small number of cats with bronchial disease.<sup>10</sup> Similarly, bronchiectasis has been reported in some cats with chronic bronchial disease.<sup>10,12</sup>

## Treatment

There is no consistently reported strategy for the treatment of bronchial disease in cats, and very little research

has been completed to evaluate specific treatments in cats. An expert panel has determined four components of asthma treatment in humans:

1. Use of objective measurements of lung function to assess asthma severity and to monitor the course of therapy
2. Establishment of environmental control measures to avoid or eliminate factors that precipitate asthma symptoms or exacerbations
3. Utilization of comprehensive pharmacologic therapy for long-term management of disease that is designed to reverse and prevent airway inflammation and to manage asthma exacerbations
4. Employment of patient education that fosters a partnership among the patient, his or her family, and clinicians<sup>35</sup>

A similar approach modified for veterinary patients and clients would be recommended in the treatment of cats with bronchial disease.

## EMERGENCY MANAGEMENT

In cats that present with acute, severe respiratory distress (e.g., cyanosis and open mouth breathing), diagnostic tests should be delayed, stress should be minimized, and an oxygen enriched environment (oxygen cage with  $F_{iO_2}$  of at least 40%) should be provided. Initially, bronchodilator therapy (e.g., terbutaline 0.01 mg/kg IV, IM, or SC) should be used to combat acute bronchoconstriction. Inhaled bronchodilator medication (e.g., albuterol) may be used if the equipment is available and if the patient tolerates this method of administration. Visual inspection of respiratory rate and effort



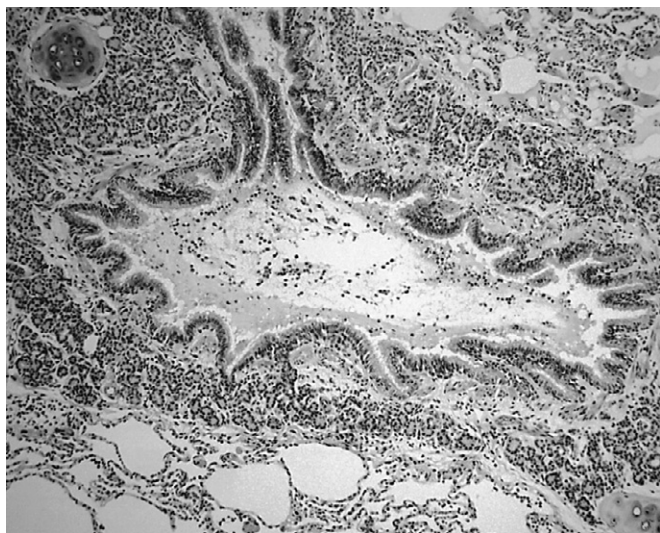

**Figure 53-4.** Histological section of a bronchus from a cat with bronchial disease. Note accumulation of mucus and inflammatory cells in the lumen, epithelial hyperplasia and folding, smooth muscle hypertrophy, and increased numbers of mucous glands (200 $\times$ ). (Courtesy of Dr. Margaret A. Miller, University of Missouri, Columbia.)



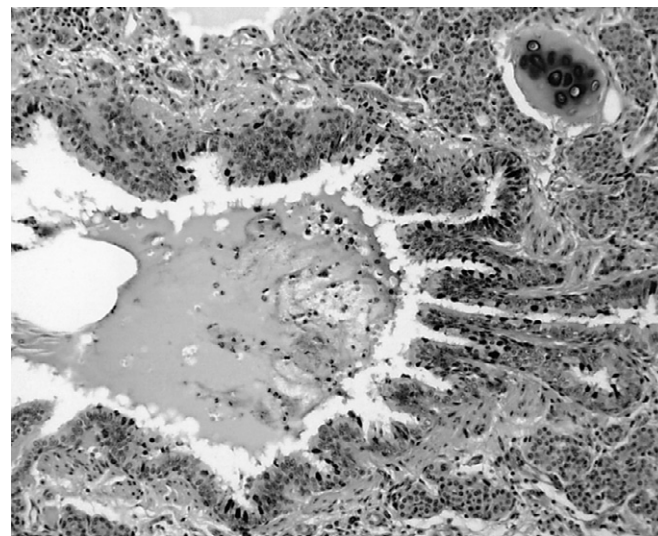

**Figure 53-5.** Histological section of a bronchus from a cat with bronchial disease. Note accumulation of mucus and inflammatory cells in the lumen, epithelial hyperplasia and folding, smooth muscle hypertrophy, and increased numbers of mucous glands. The Alcian blue/PAS stain (pH 2.5) highlights the numerous epithelial goblet cells (400 $\times$ ). (Courtesy of Dr. Margaret A. Miller, University of Missouri, Columbia.)

during the first hour of therapy will allow assessment of the therapeutic response. A positive response is expected within 30 to 45 minutes, and is indicated by a decrease in respiratory frequency and effort. If the cat does not respond favorably in that time, a repeated dose of bronchodilator medication is warranted and a rapidly acting corticosteroid (e.g., dexamethasone 0.25 to 2 mg/kg IV or IM) should be administered. If no response is seen to this combination of drugs, alternate causes for dyspnea should be investigated. If the cat remains severely dyspneic, intubation and positive pressure ventilation with 100% oxygen may be needed to facilitate diagnostic testing, including radiography, cardiac evaluation, and respiratory tract cytology and bacteriology.

Once the patient is stable, a complete diagnostic evaluation for feline asthma as outlined above is recommended. If corticosteroids have been administered to control respiratory distress, airway cytology may lack the classic inflammatory response and may therefore be of diminished benefit.

Atropine is an effective bronchodilator; however, its anticholinergic effects can cause tachycardia and inspissation of bronchial mucus that might worsen airway obstruction. Epinephrine is also a potent bronchodilator, but it should only be used in cats that are dying or those in which cardiac disease has been ruled out because its alpha and beta-1 agonist activities may cause arrhythmias, vasoconstriction, and systemic hypertension. Aminophylline exhibits weaker bronchodilatory activity than terbutaline and is not recommended as the first choice in emergency situations. Beta-blockers (e.g., propranolol and atenolol) should not be administered to cats in which bronchial disease is a possible cause for respiratory distress. Cats rely heavily on sympathetic tone for bronchodilation, and inhibition of beta-agonist activity may have dire consequences in these patients.

Initiation of emergency medications at home may be recommended in cats with a previous diagnosis of asthma that experience frequent asthma attacks. An injection of terbutaline or a dose of inhaled albuterol can be given by the owner at the onset of acute dyspnea; however, emergency veterinary attention should be sought if no response is seen within 15 to 30 minutes. It is important to stress that proper diagnosis and chronic therapy should be pursued in such cases.

## CHRONIC THERAPY

### Decrease Allergen/Irritant Exposure

Because environmental allergens and nonspecific irritants may be important risk factors in the initiation and exacerbation of asthma in cats, asthma care may be improved by identification of offending allergens and institution of steps to avoid these in the environment. A therapeutic trial of isolation in one room where allergens are minimized may help determine the degree of effect that allergens play in an individual cat's bronchial disease. Similarly, switching the cat's litter, especially eliminating dust and perfumes, may assist in diminishing clinical signs of asthma.

## Corticosteroids

The most consistent, reliable, and effective treatment for feline asthma or bronchitis is high-dose (initially), long-term, oral corticosteroids. Reduction of underlying inflammation is recommended even in relatively asymptomatic cats because human asthmatics often have evidence of chronic airway inflammation even when clinical signs are not present.<sup>36</sup> Inhaled corticosteroids are utilized principally in humans, thereby allowing the topical use of an extremely effective drug without the degree of harmful side effects that systemic corticosteroids can induce. Cats can be treated with inhaled corticosteroids using pediatric spacers and aerosolization chambers, but administration can be expensive, labor-intensive, and may not be well tolerated. Fortunately most cats are relatively resistant to the health-threatening side effects of systemic corticosteroids, which can be used safely in the majority of cats. Oral prednisone or prednisolone (1 to 2 mg/kg PO BID for 7 to 10 days) is recommended, with a slow taper of the dose over 2 to 3 months in cats that respond. No benefit has been reported for the use of longer-acting oral corticosteroids. Long-acting repository glucocorticoids can be used as an alternative when owners are unable to medicate the cat orally. Methylprednisolone acetate (Depo-Medrol®) can be given at a dose of 10 to 20 mg/cat IM or SC every 2 to 4 weeks.

## Bronchodilators

Bronchodilators seem to be most useful in human and feline patients during acute exacerbations caused by bronchoconstriction. These agents may also be utilized in chronic management in an attempt to decrease the dose of corticosteroids needed to control clinical signs, especially if corticosteroid-induced side effects (e.g., diabetes mellitus or concurrent infectious diseases) become problematic. The primary goal of therapy, however, should be to control the underlying airway inflammation, and substitution of systemic corticosteroids by inhalant corticosteroids may be more appropriate in these situations. Bronchodilators may also be added to chronic therapy if corticosteroid administration alone does not induce a sufficient decrease in symptoms.

Bronchoconstriction can be reversed using beta-2 adrenergic agonists (e.g., terbutaline 0.625 mg PO BID) in some cats with asthmatic signs that have airway hyperreactivity or increased airway resistance.<sup>6,37</sup> Cats that have airway obstruction due to remodeling of the airways are less likely to show a positive response. Beta-agonists are effective for quick relief of bronchospasm because of their direct action to induce smooth muscle relaxation, and injectable terbutaline is recommended for management of acute exacerbations of asthma. Potential side effects of terbutaline administration include tachycardia, agitation and hypotension due to slight beta-1 agonist activity.

Methylxanthine derivatives (e.g., theophylline and aminophylline) have been used extensively, and may be useful in some cats with bronchopulmonary disease. This class of drug appears to cause bronchodilation via



a combination of mechanisms. Theophylline may inhibit a phosphodiesterase isoenzyme, increasing cAMP concentrations and causing bronchodilation; it may inhibit adenosine, a mediator of bronchoconstriction; or it may interfere with intracellular calcium mobilization. Other positive effects on the respiratory tract include inhibition of mast cell degranulation and increased strength of respiratory muscles. Pharmacokinetic studies have established a dose for long-acting oral preparations of theophylline (Theo-Dur® tablets or Slo-Bid® glyrocaps) of 20 to 25 mg/kg PO every 24 hours in the evening.<sup>38,39</sup> These drugs are not currently on the human market, and it is not known whether generic long-acting theophylline products are bioequivalent in the cat. A suggested initial dosage of generic sustained-release theophylline is 10 mg/kg PO once daily in the evening.

### Cyproheptadine

*In vitro* studies have shown that serotonin, a mediator released from mast cells, contributes to airway smooth muscle contraction; and that cyproheptadine, a serotonin antagonist, significantly attenuates this response.<sup>5</sup> Reports have not been published to corroborate this response in the clinical setting; however, it is possible that blockade of serotonin might alleviate clinical signs *in vivo*. A trial of cyproheptadine (1 to 4 mg/cat PO BID) can be utilized in cats in which high doses of corticosteroids and bronchodilators are not effective in eliminating the clinical signs of cats with bronchial disease. Potential side effects of cyproheptadine are related to its other antiserotonin effects, and include lethargy and increased appetite. Approximately 2½ days are required to reach steady-state drug concentrations, and several more days may be required to appreciate a clinical response.<sup>40</sup>

### Cyclosporine

With knowledge of the role activated T cells play in the pathophysiology of asthma, it can be theorized that cyclosporine, a potent inhibitor of T cell activation, may be effective in asthma therapy. In cats with experimentally-induced asthma, cyclosporine therapy diminished structural derangements in airway histopathology and attenuated functional changes in airway reactivity.<sup>3</sup> Cyclosporine therapy might be indicated for those cats with especially severe or end-stage bronchial disease, or for those that are unresponsive to more standard medical management, although no clinical trials have been carried out to date. Based upon studies in experimentally-induced feline asthma,<sup>1,3</sup> the initial recommended dose is 10 mg/kg PO BID (olive oil-based Sandimmune®) or 3 mg/kg PO BID (microemulsion Neoral®); however, cyclosporine blood levels should be checked weekly until a stable, therapeutic dose (500 to 1000 ng/ml whole blood trough level) is achieved, and then evaluated monthly thereafter. Experience with cats receiving renal transplants indicates that lower doses of cyclosporine and whole blood trough levels between 250 and 500 ng/ml may achieve immunosuppression.<sup>41</sup> Continued monitoring of blood levels is important because the oral absorption of

cyclosporine is unpredictable. Feeding a high-fat meal at the time of cyclosporine administration may increase its oral bioavailability.

### Leukotriene Modifiers

Leukotrienes are inflammatory mediators that may contribute to the pathophysiology of certain forms of asthma in humans and in some animal models by causing airway smooth muscle contraction, increased microvascular permeability, stimulation of mucus secretion, decreased mucociliary clearance, and by acting as eosinophil chemoattractant agents.<sup>42</sup> The role of leukotrienes in the pathogenesis of feline bronchial disease has not been established, and contradictory results have been reported with measurement of urine leukotriene metabolite concentrations in cats with asthma.<sup>43,44</sup> While several clinical studies have shown modest clinical improvement in asthmatic people using leukotriene receptor antagonists<sup>45</sup> or inhibitors of 5-lipoxygenase,<sup>46</sup> an *in vitro* study using feline airways demonstrated no decrease in airway contraction in response to a 5-lipoxygenase inhibitor.<sup>5</sup> Therefore, until more research is completed in cats, these medications cannot be recommended at this time.

### Antiinterleukin-5 Antibody

Interleukin-5 (IL-5), a cytokine secreted from activated T cells, appears to participate in asthma pathology by inducing eosinophil migration into the airways and bronchial hyperreactivity.<sup>14</sup> The IL-5 gene of cats has been sequenced<sup>47</sup>; however, the role of this mediator in feline bronchial disease has not yet been elucidated. Preliminary research in cats with experimentally induced asthma treated with a nebulized anti-IL-5 antibody appears promising,<sup>48</sup> but more information is required before its use can be recommended.

### Antibiotics

Respiratory bacterial infections are rarely associated with clinical bronchial disease in cats, and bacteria may be cultured from tracheobronchial washes in healthy cats.<sup>6</sup> Therefore, antibiotics are rarely indicated or effective for the treatment of asthma in cats. Exceptions include cats in which a pure, heavy growth of bacteria is grown on the primary culture plate; and those in which *Mycoplasma* spp. is cultured. *Mycoplasma* spp. have not been found to colonize the lower respiratory tract of healthy cats<sup>23,24</sup>; therefore, a trial of doxycycline or other anti-mycoplasma antibiotics might be considered pending culture results.

### Inhaled Medications

Medications for respiratory conditions given via inhalation offer the advantage of high drug concentrations within the airways while attenuating systemic side effects. Inhaled corticosteroids and bronchodilators are the current standard of care for human asthmatic patients. Controlled clinical trials on the use of inhaled medications in cats have not yet been reported; however, anec-

dotal recommendations have been presented.<sup>43</sup> The primary disadvantage of utilizing this method of treatment in feline patients is their lack of tolerance of the face mask that is placed over the nose and mouth, especially when symptoms of respiratory distress are present. The use of inhalant medications in cats requires three pieces of equipment:

1. The metered dose inhaler (MDI) that contains the medication
2. A spacer into which the medication is sprayed so that activation of the MDI does not need to be coordinated with inhalation
3. An anesthetic face mask that connects the spacer with the cat's mouth and nose.

This type of apparatus is used to treat infants or children suffering from asthma. The recommended protocol for cats entails fitting the three pieces of equipment together, actuating (spraying) the MDI to fill the spacer with medication, then placing the face mask over the cat's nose and mouth for 7 to 10 inspirations.<sup>43</sup> Recommended inhaled medications include albuterol (Ventolin®, Proventil®), a short-acting beta-2 agonist bronchodilator used for acute worsening of symptoms; salmeterol (Serevent®), a long-acting beta-2 agonist bronchodilator; and/or fluticasone propionate (Flovent®, 110-220 µg/puff), a corticosteroid utilized as chronic therapy.<sup>43</sup> Future clinical reports on the response to inhaled medication will help guide therapy. In general, the type of medication and frequency of administration need to be tailored to each patient's symptoms and concurrent oral medications, and adjusted based upon response.

## Monitoring

Evaluation of clinical response to treatment is the usual and most practical means of monitoring cats with bronchial disease. Effective therapy should eliminate or significantly minimize the clinical signs. Repeating thoracic radiographs to compare with those taken prior to therapy provides an objective means to evaluate the response to treatment. The diagnosis of bronchial disease should be questioned if a significant response is not appreciated within 1 to 2 weeks of initiating proper treatment. Ensuring that the owner has been able to medicate the cat at home is imperative in the evaluation of clinical response to therapy. If a cat has not responded to proper therapy and other diseases have been ruled out, a trial of injectable methylprednisolone acetate should be considered. Measurement of lung function, if available, would provide an objective evaluation of both initial disease severity and response to therapy.

## Outcome and Prognosis

The majority of cats with bronchial disease respond to appropriate therapy, yet it should be assumed that lifelong treatment may be required. Spontaneous resolution of asthma is relatively common in children that grow out of their asthma as they become adults. Although this sce-

nario has not been documented in cats, some feline patients with bronchial disease can be tapered off their medications with no apparent return of symptoms. A small percentage of cats may succumb to acute, severe bronchoconstriction and subsequent respiratory distress, especially when proper emergency therapy is delayed. Some owners may choose euthanasia for cats that do not quickly respond to chronic therapy, those that do not tolerate the administration of medications, or those that experience severe drug side effects.

## Areas for Further Research

No clinical studies have been published comparing different treatment modalities for bronchial disease in cats. Most of the information in this area is extrapolated from research in human patients, and opinions regarding therapy in cats are shared from veterinarian to veterinarian via anecdotal reports. One difficulty causing the shortfall of research is the lack of an easily obtained, readily available, objective method for obtaining a definitive diagnosis.

Asthma appears to be more prevalent in some families, and children that have a close relative with asthma or allergies have a higher incidence of asthma. Identification of genes associated with asthma will allow further understanding of its pathophysiology, and can improve diagnostic capabilities and early therapeutic intervention.

## REFERENCES

1. Mitchell RW, Cozzi P, Ndukwu IM et al: Differential effects of cyclosporine A after acute antigen challenge in sensitized cats in vivo and ex vivo, *Br J Pharmacol* 123:1198-1204, 1998.
2. Mitchell RW, Ndukwu IM, Leff AR et al: Muscarinic hyperresponsiveness of antigen-sensitized feline airway smooth muscle *in vitro*, *Am J Vet Res* 58(6):672-676, 1997.
3. Padrid PA, Cozzi P, Leff AR: Cyclosporine A inhibits airway reactivity and remodeling after chronic antigen challenge in cats, *Am J Respir Crit Care Med* 154:1812-1818, 1996.
4. Padrid P, Snook S, Finucane T et al: Persistent airway hyperresponsiveness and histologic alterations after chronic antigen challenge in cats, *Am J Respir Crit Care Med* 151:184-193, 1995.
5. Padrid PA, Mitchell RW, Ndukwu IM et al: Cyproheptadine-induced attenuation of type-I immediate-hypersensitivity reactions of airway smooth muscle from immune-sensitized cats, *Am J Vet Res* 56(1):109-115, 1995.
6. Dye JA, McKiernan BC, Rozanski EA et al: Bronchopulmonary disease in the cat: Historical, physical, radiographic, clinicopathologic, and pulmonary functional evaluation of 24 affected and 15 healthy cats, *J Vet Intern Med* 10(6):385-400, 1996.
7. Moise NS, Wiedenkeller D, Yeager AE et al: Clinical, radiographic, and bronchial cytologic features of cats with bronchial disease: 65 cases (1980-1986), *J Am Vet Med Assoc* 194(10):1467-1473, 1989.
8. Corcoran BM, Foster DJ, Luis Fuentes V: Feline asthma syndrome: A retrospective study of the clinical presentation in 29 cats, *J Sm Anim Pract* 36:481-488, 1995.
9. Greenlee PG, Roszel JF: Feline bronchial cytology: Histologic/cytologic correlation in 22 cats, *Vet Pathol* 21:308-315, 1984.
10. Howard EB, Ryan CP: Chronic obstructive pulmonary disease in the domestic cat, *Calif Vet* 6:7-11, 1982.
11. West JB: Mechanics of breathing. In West JB, editor: *Respiratory physiology: The essentials*, ed 5, Baltimore, 1995, Williams & Wilkins.
12. Norris CR, Samii VF: Clinical, radiographic, and pathologic features of bronchiectasis in cats: 12 cases (1987-1999), *J Am Vet Med Assoc* 216(4):530-534, 2000.

13. Korpas J, Tomori Z: Cough and other respiratory reflexes. In Herzog H, editor: *Progress in respiration research*, vol 12, Basel, Switzerland, 1979, S. Karger.
14. Weller P: The immunobiology of eosinophils, *N Engl J Med* 324:1110-1118, 1991.
15. Hogan SP, Koskinen A, Matthaei KI et al: Interleukin-5-producing CD4+ T cells play a pivotal role in aeroallergen-induced eosinophilia, bronchial hyperreactivity, and lung damage in mice, *Am J Respir Crit Care Med* 157:210-218, 1998.
16. Albelda SM: Endothelial and epithelial cell adhesion molecules, *Am J Respir Cell Mol Biol* 4:195-203, 1991.
17. Wegener CD, Gundel RH, Reilly P et al: Intercellular adhesion molecule-1 (ICAM-1) in the pathogenesis of asthma, *Science* 247:456-459, 1990.
18. Sporik R, Holgate ST, Platts-Mills TA et al: Exposure to house-dust mite allergen (Der p1) and the development of asthma in childhood, *N Engl J Med* 323:502-507, 1990.
19. Wills-Karp M: Immunologic basis of antigen-induced airway hyperresponsiveness, *Ann Rev Immunol* 17:255-281, 1999.
20. Johnston SL, Pattemore PK, Sanderson G et al: Community study of role of viral infections in exacerbations of asthma in 9-11 year old children, *BMJ* 310:1225-1228, 1995.
21. Martinez FD, Wright AL, Taussig LM et al: Asthma and wheezing in the first six years of life, *N Engl J Med* 332:133-138, 1995.
22. Shaheen SO, Aaby P, Hale AJ et al: Measles and atopy in Guinea-Bissau, *Lancet* 347:1792-1796, 1996.
23. Padrid PA, Feldman BF, Funk K et al: Cytologic, microbiologic, and biochemical analysis of bronchoalveolar lavage fluid obtained from 24 healthy cats, *Am J Vet Res* 52(8):1300-1307, 1991.
24. Randolph JF, Moise NS, Scarlett JM et al: Prevalence of mycoplasmal and ureoplasmal recovery from tracheobronchial lavages and of mycoplasmal recovery from pharyngeal swab specimens in cats with or without pulmonary disease, *Am J Vet Res* 54(6):897-900, 1993.
25. Borson DB, Brokaw JJ, Sekizawa K et al: Neutral endopeptidase and neurogenic inflammation in rats with respiratory infections, *J Appl Physiol* 66(6):2653-2658, 1989.
26. Tamaoki J, Chiyotani A, Tagaya E et al: Airway hyper-responsiveness to neurokinin A and bradykinin following *Mycoplasma pneumoniae* infection associated with reduced epithelial neutral endopeptidase, *Microbiol* 144(Pt 9):2481-2486, 1998.
27. Welsh RD: *Bordetella bronchiseptica* infections in cats, *J Am Anim Hosp Assoc* 32(2):153-158, 1996.
28. Hardie EM, Ramirez O, Clary EM et al: Abnormalities of the thoracic bellows: Stress fractures of the ribs and hiatal hernia, *J Vet Intern Med* 12(4):279-287, 1998.
29. Hawkins EC et al: Cytologic characterization of bronchoalveolar lavage fluid collected through an endotracheal tube in cats, *Am J Vet Res* 55(6):795-802, 1994.
30. McCarthy G, Quinn PJ: The development of lavage procedures for the upper and lower respiratory tract of the cat, *Irish Vet J* 40:6-9, 1986.
31. McCarthy GM, Quinn PJ: Bronchoalveolar lavage in the cat: Cytological findings, *Can J Vet Res* 53:259-263, 1989.
32. West JB: Tests of pulmonary function. In West JB, editor: *Respiratory Physiology: The essentials*, ed 5, Baltimore, 1995, Williams & Wilkins.
33. McKiernan BC, Dye JA, Rozanski EA: Tidal breathing flow-volume loops in healthy and bronchitic cats, *J Vet Intern Med* 7(6):388-393, 1993.
34. Hoffman AM, Dhupa N, Cimetti L: Airway reactivity measured by barometric whole-body plethysmography in healthy cats, *Am J Vet Res* 60(12):1487-1492, 1999.
35. National Asthma Education and Prevention Program: *Expert Panel report 2: Guidelines for the diagnosis and management of asthma* (National Institutes of Health pub no 97-4051), Bethesda, MD, 1997, NIH.
36. Beasley R, Roche WR, Roberts JA et al: Cellular events in the bronchi in mild asthma and after bronchial provocation, *Am Rev Respir Dis* 139:806-817, 1989.
37. McKiernan BC, Johnson LR: Clinical pulmonary function testing in dogs and cats, *Vet Clin North Am Small Anim Pract* 22(5):1087-1099, 1992.
38. Dye JA, McKiernan BC, Jones SD et al: Sustained-release theophylline pharmacokinetics in the cat, *J Vet Pharmacol Therap* 12:133-140, 1989.
39. Dye JA, McKiernan BC, Neff-Davis CA et al: Chronopharmacokinetics of theophylline in the cat, *J Vet Pharmacol Therap* 13:278-286, 1990.
40. Norris CR, Boothe DM, Esparza T et al: Disposition of cyproheptadine in cats after intravenous or oral administration of a single dose, *Am J Vet Res* 59(1):79-81, 1998.
41. Gregory CR: Immunosuppressive agents. In Bonagura JD, editor: *Kirk's current veterinary therapy: Small animal practice*, vol. 13, Philadelphia, 2000, WB Saunders.
42. Busse WW: Leukotrienes and inflammation, *Am J Respir Crit Care Med* 157:S210-S213, 1998.
43. Padrid P: Feline asthma: Diagnosis and treatment, *Vet Clin North Am Small Anim Pract* 30(6):1279-1293, 2000.
44. Mellema MS, Gershwin LJ, Norris CR: Urinary leukotriene E4 levels in cats with allergic bronchitis [abstract], *Proceedings of the 17th annual forum Am Coll Vet Intern Med* 724, 1999.
45. Lofdahl CG, Reiss TF, Leff JA et al: Randomized, placebo controlled trial of effect of a leukotriene receptor antagonist, montelukast, on tapering inhaled corticosteroids in asthmatic patients, *BMJ* 319:87-90, 1999.
46. Liu MC, Dube LM, Lancaster J: Acute and chronic effects of a 5-lipoxygenase inhibitor in asthma: A 6-month randomized multicenter trial, *J Allergy Clin Immunol* 98:859-871, 1996.
47. Padrid PA, Qin Y, Wells TNC et al: Sequence and structural analysis of feline interleukin-5 cDNA, *Am J Vet Res* 59(10):1263-1269, 1998.
48. Padrid P: CVT update: Feline asthma. In Bonagura JD, editor: *Kirk's current veterinary therapy: Small animal practice*, vol. 13, Philadelphia, 2000, WB Saunders.